

DAFTAR PUSTAKA

- Andarmoyo, S. and Nurhayati, T. (2014) 'Laki-laki dan riwayat keluarga dengan penyakit jantung koroner (PJK) beresiko terhadap kejadian PJK', *IEEE International Conference on Acoustics, Speech, and Signal Processing (ICASSP) 2017*, 7(1), pp. 11–20. Available at: <http://eprints.umpo.ac.id/3963/>.
- Augat, P., Claes, L. and Eckert-h, K. (2002) 'The effect of mechanical stability on local vascularization and tissue differentiation in callus healing', 20, pp. 1099–1105.
- Bahney, C.S. *et al.* (2019) 'Cellular biology of fracture healing', *Journal of Orthopaedic Research*, 37(1), pp. 35–50. Available at: <https://doi.org/10.1002/jor.24170>.
- Balachandran, S. *et al.* (2016) 'Risk Factors for Sternal Complications After Cardiac Operations: A Systematic Review', *Annals of Thoracic Surgery*, 102(6), pp. 2109–2117. Available at: <https://doi.org/10.1016/j.athoracsur.2016.05.047>.
- Balachandran, S. *et al.* (2017) 'Is ultrasound a reliable and precise measure of sternal micromotion in acute patients after cardiac surgery?', *International Journal of Therapy and Rehabilitation*, 24(2), pp. 62–70. Available at: <https://doi.org/10.12968/ijtr.2017.24.2.62>.
- Balachandran, S. *et al.* (2019) 'Motion at the Sternal Edges During Upper Limb and Trunk Tasks In-Vivo as Measured by Real-Time Ultrasound Following Cardiac Surgery: A Three-Month Prospective, Observational Study', *Heart Lung and Circulation*, 28(8), pp. 1283–1291. Available at: <https://doi.org/10.1016/j.hlc.2018.05.195>.
- Binti, K. and Ali, M. (2017) *Physical Function and Sternal Management Following Cardiac Surgery via Median Sternotomy*.
- Boiselle, P.M. *et al.* (1999) 'Wandering wires: frequency of sternal wireabnormalities in patients with sternal dehiscence', *Most*, (September),

pp. 777–780.

- Claes, L., Eckert-Hübner, K. and Augat, P. (2003) ‘The fracture gap size influences the local vascularization and tissue differentiation in callus healing’, *Langenbeck’s Archives of Surgery*, 388(5), pp. 316–322. Available at: <https://doi.org/10.1007/s00423-003-0396-0>.
- Claes, L.E. and Heigele, C.A. (1999) ‘Magnitudes of local stress and strain along bony surfaces predict the course and type of fracture healing’, *Journal of Biomechanics*, 32(3), pp. 255–266. Available at: [https://doi.org/10.1016/S0021-9290\(98\)00153-5](https://doi.org/10.1016/S0021-9290(98)00153-5).
- Duraikannu, C., Noronha, O. V. and Sundarrajan, P. (2016) ‘MDCT evaluation of sternal variations: Pictorial essay’, *Indian Journal of Radiology and Imaging*, 26(2), pp. 185–194. Available at: <https://doi.org/10.4103/0971-3026.184407>.
- El-Ansary, D. *et al.* (2000) ‘Sternal instability following coronary artery bypass grafting’, *Physiotherapy Theory and Practice*, 16(1), pp. 27–33. Available at: <https://doi.org/10.1080/095939800307584>.
- El-Ansary, D. *et al.* (2016) ‘Real-time ultrasound assessment of sternal stability in adhesive-enhanced sternal closure’, *Journal of Translational Science*, 1(3), pp. 65–68. Available at: <https://doi.org/10.15761/jts.1000115>.
- El-Ansary, D. *et al.* (2018) ‘Physical Assessment of Sternal Stability Following a Median Sternotomy for Cardiac Surgery: Validity and Reliability of the Sternal Instability Scale (SIS)’, *International Journal of Physical Therapy & Rehabilitation*, 4(1). Available at: <https://doi.org/10.15344/2455-7498/2018/140>.
- El-Ansary, D., Waddington, G. and Adams, R. (2007a) ‘Relationship between pain and upper limb movement in patients with chronic sternal instability following cardiac surgery’, *Physiotherapy Theory and Practice*, 23(5), pp. 273–280. Available at: <https://doi.org/10.1080/09593980701209402>.
- El-Ansary, D., Waddington, G. and Adams, R. (2007b) ‘Trunk stabilisation exercises reduce sternal separation in chronic sternal instability after cardiac surgery: A randomised cross-over trial’, *Australian Journal of Physiotherapy*, 53(4), pp. 255–260. Available at: [59](https://doi.org/10.1016/S0004-</p></div><div data-bbox=)

9514(07)70006-5.

- Escovitz, E.S., Okulski, T.A. and Lapayowker, M.S. (1976) 'The midsternal stripe: a sign of dehiscence following median sternotomy', *Radiology*, 121(3 I), pp. 521–524. Available at: <https://doi.org/10.1148/121.3.521>.
- Fuller, L.M. *et al.* (2018) 'Reliability of sternal instability scale (Sis) for transverse sternotomy in lung transplantation (ltx)', *Physiotherapy Theory and Practice*, 34(12), pp. 931–934. Available at: <https://doi.org/10.1080/09593985.2018.1431342>.
- Gao, Z. *et al.* (2019) 'Gender differences in cardiovascular disease', *Medicine in Novel Technology and Devices*, 4(October), p. 100025. Available at: <https://doi.org/10.1016/j.medntd.2019.100025>.
- Goodman, L.R., Teplick, S.K. and Kay, H. (1983) 'Computed the Normal Tomography Sternum of'.
- Graeber, G.M. and Nazim, M. (2007) 'The Anatomy of the Ribs and the Sternum and Their Relationship to Chest Wall Structure and Function', *Thoracic Surgery Clinics*, 17(4), pp. 473–489. Available at: <https://doi.org/10.1016/j.thorsurg.2006.12.010>.
- Green's, R. and (2001) *Fractures in adults*. Lippincott: Williams and Wilkins.
- Haefeli, M. and Elfering, A. (2006) 'Pain assessment', *European Spine Journal*, 15(SUPPL. 1), pp. 17–24. Available at: <https://doi.org/10.1007/s00586-005-1044-x>.
- Hautalahti, J. (2019) 'Sternal Stability after Cardiac Surgery. Assessments by vibration transmittance and symptoms suggestive of postoperative sternal instability'. Available at: <http://um.fi/URN:ISBN:978-952-03-1266-4>.
- Hawker, G.A. *et al.* (2011) 'Measures of adult pain: Visual Analog Scale for Pain (VAS Pain), Numeric Rating Scale for Pain (NRS Pain), McGill Pain Questionnaire (MPQ), Short-Form McGill Pain Questionnaire (SF-MPQ), Chronic Pain Grade Scale (CPGS), Short Form-36 Bodily Pain Scale (SF)', *Arthritis Care and Research*, 63(SUPPL. 11), pp. 240–252. Available at: <https://doi.org/10.1002/acr.20543>.
- Hayuningrat, P.K., Soebroto, H. and Rahardjo, P. (2020) 'Comparison of stability

- and sternum healing rate in clinical and ultrasonography (USG) between stainless steel wire and polydioxanone yarn in children heart surgery operation', *Indian Journal of Forensic Medicine and Toxicology*, 14(2), pp. 1846–1852. Available at: <https://doi.org/10.37200/IJPR/V24I2/PR200737>.
- Hota, P. *et al.* (2018) 'Poststernotomy complications: A multimodal review of normal and abnormal postoperative imaging findings', *American Journal of Roentgenology*, 211(6), pp. 1194–1205. Available at: <https://doi.org/10.2214/AJR.18.19782>.
- Jazrawi, L.M. *et al.* (1998) 'Bone and cartilage formation in an experimental model of distraction osteogenesis.', *Journal of orthopaedic trauma*, 12(2), pp. 111–116. Available at: <https://doi.org/10.1097/00005131-199802000-00008>.
- Jin, W. *et al.* (2006) 'Diagnostic values of sonography for assessment of sternal fractures compared with conventional radiography and bone scans', *Journal of Ultrasound in Medicine*, 25(10), pp. 1263–1268. Available at: <https://doi.org/10.7863/jum.2006.25.10.1263>.
- Karcioğlu, Ö. (2018) 'An Eternal Challenge: Assessment and Documentation of Acute Pain in the Emergency Setting', *Journal of Anesthesia & Intensive Care Medicine*, 5(3), pp. 1–7. Available at: <https://doi.org/10.19080/jaicm.2018.05.555665>.
- Katijjahbe, M.A. *et al.* (2017) 'The Sternal Management Accelerated Recovery Trial (S.M.A.R.T) - standard restrictive versus an intervention of modified sternal precautions following cardiac surgery via median sternotomy: Study protocol for a randomised controlled trial', *Trials*, 18(1), pp. 1–14. Available at: <https://doi.org/10.1186/s13063-017-1974-8>.
- Katijjahbe, M.A. *et al.* (2018) 'Standard restrictive sternal precautions and modified sternal precautions had similar effects in people after cardiac surgery via median sternotomy ('sMART' Trial): a randomised trial', *Journal of Physiotherapy*, 64(2), pp. 97–106. Available at: <https://doi.org/10.1016/j.jphys.2018.02.013>.
- Kay, H.R. *et al.* (1983) 'Use of Computed Tomography to Assess Mediastinal Complications after Median Sternotomy', *Annals of Thoracic Surgery*, 36(6),

- pp. 706–714. Available at: [https://doi.org/10.1016/S0003-4975\(10\)60283-4](https://doi.org/10.1016/S0003-4975(10)60283-4).
- Kumar, G. and Narayan, B. (2014) ‘The biology of fracture healing in long bones’, *Classic Papers in Orthopaedics*, pp. 531–533. Available at: https://doi.org/10.1007/978-1-4471-5451-8_139.
- Li, A.E. and Fishman, E.K. (2003) ‘Evaluation of complications after sternotomy using single- and multidetector CT with three-dimensional volume rendering’, *American Journal of Roentgenology*, 181(4), pp. 1065–1070. Available at: <https://doi.org/10.2214/ajr.181.4.1811065>.
- Loboa, E.G., Beaupré, G.S. and Carter, D.R. (2001) ‘Mechanobiology of initial pseudarthrosis formation with oblique fractures’, *Journal of Orthopaedic Research*, 19(6), pp. 1067–1072. Available at: [https://doi.org/10.1016/S0736-0266\(01\)00028-6](https://doi.org/10.1016/S0736-0266(01)00028-6).
- Matache, R. *et al.* (2016) ‘Median sternotomy - gold standard incision for cardiac surgeons’, *Journal of Clinical and Investigative Surgery*, 1(1), pp. 33–40. Available at: <https://doi.org/10.25083/2559.5555.11.3340>.
- Melly, L. *et al.* (2018) ‘Fifty years of coronary artery bypass grafting’, *Journal of Thoracic Disease*, 10(3), pp. 1960–1967. Available at: <https://doi.org/10.21037/jtd.2018.02.43>.
- Nickson, C. and Rippey, J. (2011) ‘Ultrasonography of sternal fractures’, *Australasian Journal of Ultrasound in Medicine*, 14(4), pp. 6–11. Available at: <https://doi.org/10.1002/j.2205-0140.2011.tb00131.x>.
- Peivandi, A.A. *et al.* (2006) ‘Early detection of sternal dehiscence by conventional chest X-ray’, *Thoracic and Cardiovascular Surgeon*, 54(2), pp. 108–111. Available at: <https://doi.org/10.1055/s-2005-872864>.
- Ramzisham, A.-R.M. *et al.* (2009) ‘Figure-of-Eight vs. Interrupted Sternal Wire Closure of Median Sternotomy’, *Asian Cardiovascular and Thoracic Annals*, 17(6), pp. 587–591. Available at: <https://doi.org/10.1177/0218492309348948>.
- Reser, D. *et al.* (2015) ‘Median sternotomy’, *Multimedia manual of cardiothoracic surgery: MMCTS / European Association for Cardio-Thoracic Surgery*, 2015(July), pp. 1–5. Available at: <https://doi.org/10.1093/mmcts/mmvt017>.

- Restrepo, C.S. *et al.* (2009) 'Imaging appearances of the sternum and sternoclavicular joints', *Radiographics*, 29(3), pp. 839–859. Available at: <https://doi.org/10.1148/rg.293055136>.
- Roby-Brami, A. *et al.* (2020) 'Orientation of the head and trunk during functional upper limb movement', *Applied Sciences (Switzerland)*, 10(6), pp. 1–15. Available at: <https://doi.org/10.3390/app10062115>.
- Sheen, J.G. (2021) 'Fracture Healing Overview - StatPearls - NCBI Bookshelf', *Ncbi* [Preprint]. Available at: <https://www.ncbi.nlm.nih.gov/books/NBK551678/>.
- Shin, M.S., Berland, L.L. and Ho, K.J. (1986) 'Computed tomography evaluation of primary and secondary sternal neoplasms', *Journal of Computed Tomography*, 10(1), pp. 27–32. Available at: [https://doi.org/10.1016/0149-936X\(86\)90005-6](https://doi.org/10.1016/0149-936X(86)90005-6).
- Teplick, K. (1983) 'Complications Sternotomy: Tomographic of Median Evaluation', *American Journal of Roentgenology*, 141, pp. 225–230.
- Tunçay, A. *et al.* (2015) 'Vitalitec International, The Sternal Closure Device: A novel closure technique for sternal dehiscence', *Journal of Clinical and Experimental Investigations*, 5(4), pp. 534–538. Available at: <https://doi.org/10.5799/ahinjs.01.2014.04.0452>.
- Voss, B. *et al.* (2008) 'Sternal reconstruction with titanium plates in complicated sternal dehiscence', *European Journal of Cardio-thoracic Surgery*, 34(1), pp. 139–145. Available at: <https://doi.org/10.1016/j.ejcts.2008.03.030>.
- Wang, B. *et al.* (2019) 'Analysis of sternal healing after median sternotomy in low risk patients at midterm follow-up: Retrospective cohort study from two centres', *Journal of Cardiothoracic Surgery*, 14(1), pp. 1–7. Available at: <https://doi.org/10.1186/s13019-019-1000-1>.

LAMPIRAN

Lampiran 1



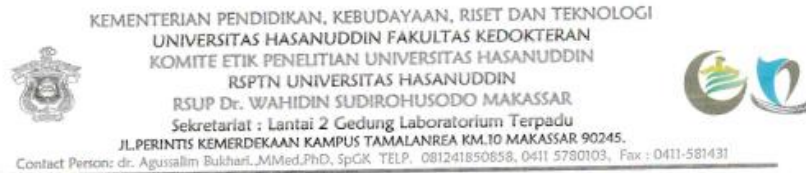

REKOMENDASI PERSETUJUAN ETIK

Nomor : 324/UN4.6.4.5.31/ PP36/ 2022

Tanggal: 30 Juni 2022

Dengan ini Menyatakan bahwa Protokol dan Dokumen yang Berhubungan Dengan Protokol berikut ini telah mendapatkan Persetujuan Etik :

No Protokol	UH22040194	No Sponsor	
Peneliti Utama	dr. Andi Helgasari Nurlan	Protokol	
Judul Peneliti	KORELASI STERNAL GAP PASCA STERNOTOMI YANG DIUKUR MENGGUNAKAN ULTRASONOGRAFI DENGAN STERNAL INSTABILITY SCALE (SIS) DAN DERAJAT NYERI BERDASARKAN NUMERICAL RATING SCALE (NRS)		
No Versi Protokol	2	Tanggal Versi	29 Juni 2022
No Versi PSP	2	Tanggal Versi	29 Juni 2022
Tempat Penelitian	RSUP Dr. Wahidin Sudirohusodo Makassar		
Jenis Review	<input type="checkbox"/> Exempted <input checked="" type="checkbox"/> Expedited <input type="checkbox"/> Fullboard Tanggal	Masa Berlaku	Frekuensi review
		30 Juni 2022 sampai 30 Juni 2023	lanjutan
Ketua KEP Universitas Hasanuddin	Nama Prof.Dr.dr. Suryani As'ad, M.Sc.,Sp.GK (K)	Tanda tangan	
Sekretaris KEP Universitas Hasanuddin	Nama dr. Agusallim Bukhari, M.Med.,Ph.D.,Sp.GK (K)	Tanda tangan	

Kewajiban Peneliti Utama:

- Menyerahkan Amandemen Protokol untuk persetujuan sebelum di implementasikan
- Menyerahkan Laporan SAE ke Komisi Etik dalam 24 jam dan dilengkapi dalam 7 hari dan Laporan SUSAR dalam 72 jam setelah Peneliti Utama menerima laporan
- Menyerahkan Laporan Kemajuan (progress report) setiap 6 bulan untuk penelitian resiko tinggi dan setiap setahun untuk penelitian resiko rendah
- Menyerahkan laporan akhir setelah Penelitian berakhir
- Melaporkan penyimpangan dari protokol yang disetujui (protocol deviation / violation)
- Mematuhi semua peraturan yang ditentukan

Lampiran 2



KEMENTERIAN PENDIDIKAN DAN KEBUDAYAAN
FAKULTAS KEDOKTERAN UNIVERSITAS HASANUDDIN
KOMITE ETIK PENELITIAN KESEHATAN
Sekretariat : Lantai 2 Gedung Laboratorium Terpadu
JL.PERINTIS KEMERDEKAAN KAMPUS TAMALANREA KM.10, Makassar. Telp.0411-5780103, Fax (0411)
581431.
Contact person **dr. Agussalim Bukhari,M.Med,PhD,Sp.GK** (HP. 081241850858), email: agussalimbukhari@ yahoo.com.

Lampiran 2

**FORMULIR PERSETUJUAN SETELAH PENJELASAN
(INFORMED CONSENT)**

Saya yang bertandatangan di bawah ini :

Nama :
Umur :
Masa Kerja :
Satuan :
Alamat :

setelah mendengar/membaca dan mengerti penjelasan yang diberikan mengenai tujuan, manfaat, dan apa yang akan dilakukan pada penelitian ini, menyatakan setuju untuk ikut dalam penelitian ini secara sukarela tanpa paksaan.

Saya tahu bahwa keikutsertaan saya ini bersifat sukarela tanpa paksaan, sehingga saya bisa menolak ikut atau mengundurkan diri dari penelitian ini. Saya berhak bertanya atau meminta penjelasan pada peneliti bila masih ada hal yang belum jelas atau masih ada hal yang ingin saya ketahui tentang penelitian ini.

Saya percaya bahwa keamanan dan kerahasiaan data penelitian akan terjamin dan saya dengan ini menyetujui semua data saya yang dihasilkan pada penelitian ini untuk disajikan dalam bentuk lisan maupun tulisan.

Dengan membubuhkan tandatangan saya di bawah ini, saya menegaskan keikutsertaan saya secara sukarela dalam studi penelitian ini.

Nama	Tanda tangan	Tgl/Bln/Thn
Responden
/Wali		
Saksi

(Tanda Tangan Saksi diperlukan hanya jika Partisipan tidak dapat memberikan consent/persetujuan sehingga menggunakan wali yang sah secara hukum, yaitu untuk partisipan berikut:

1. Berusia di bawah 18 tahun
2. Usia lanjut
3. Gangguan mental
4. Pasien tidak sadar
5. Dan lain-lain kondisi yang tidak memungkinkan memberikan persetujuan

Penanggung jawab penelitian :

Identitas peneliti : dr. Andi Helgasari Nurlan

Alamat : BTP Jalan Tamalanrea Selatan 2D Blok M no.45

Telepon : 08124177912

LAMPIRAN 3

CURICULUM VITAE

A. Data Pribadi

1. Nama : dr. Andi Helgasari Nurlan
2. Agama : Islam
3. Tempat/tanggal lahir : Palopo, 22 Agustus 1985
4. Alamat : BTP Jalan Tamalanrea Selatan 2D Blok M No.45
5. Nama Ayah/Ibu : Drs. Andi Nurlan Baslan, MM/ Sainur
6. Suami : dr. Jayarasti Kusumanegara, Sp.BTKV (K)

B. Riwayat Pendidikan

1. SD : SDN 80 Lalebbata Palopo
2. SMP : SMP Negeri 1 Palopo
3. SMA : SMU Negeri 3 Palopo
4. Perguruan Tinggi : Fakultas Kedokteran Universitas Muslim Indonesia, Makassar, Angkatan tahun 2003
5. Profesi Dokter : Fakultas Kedokteran Universitas Muslim Indonesia, Makassar, Angkatan tahun 2007
6. PPDS : Departemen Radiologi Fakultas Kedokteran Universitas Hasanuddin Periode Januari 2019

C. Riwayat Pekerjaan : Pegawai Negeri Sipil Kota Palopo 2011

D. Makalah pada Seminar/ Konferens ilmiah Nasional dan Internasional :

“A Rare Case of 12 Years Old Boy With A Tricuspid Atresia, Pulmonary Atresia and Doble Outlet Right Ventricle”, dibawakan pada acara PIT PSRAI 31 Juli 2021