

DAFTAR PUSTAKA

- Abbasi, Bitu dkk. 2021. Evaluation of the relationship between inpatient COVID-19 mortality and chest CT severity score. *The American Journal of Emergency Medicine*. 45: 458-463.
- Abou-Ismael, Mouhamed Yazan, dkk. 2020. The hypercoagulable state in COVID-19: Incidence, pathophysiology, and management. *Thrombosis research* 194: 101-115.
- Ackermann, Maximilian, dkk. 2020. Pulmonary vascular endothelialitis, thrombosis, and angiogenesis in Covid-19. *New England Journal of Medicine* 383.2: 120-128.
- Asakura Ogawa.2020 COVID-19-associated coagulopathy and disseminated intravascular coagulation. *International Journal of Hematology* volume 113
- Arkoudis, Nikolaos Achilleas, dkk. 2021. CT in patients with COVID-19: Imaging patterns, disease extent and evolution; our experience in a Greek reference University Hospital. *Hellenic Journal of Radiology* 6.1.
- Burhan E, Susanto AD, Nasution AM, Ginanjar E, Pitoyo CW, Susilo A, dkk. 2020. *Pedoman Tatalaksana COVID-19 Edisi 3*.
- Carotti, Marina, dkk. 2020. Chest CT features of coronavirus disease 2019 (COVID-19) pneumonia: key points for radiologists. *La rad*
- Calabrese Leonard, Lenfant,Cassandra Calabrese.2021 Cytokine storm release syndrome and the prospects for immunotherapy with COVID-19, part 4: The role of JAK inhibition *Cleveland Clinic*

- Dahlan, Sopiudin. 2010. Besar Sampel dan Cara Pengambilan Sampel dalam Penelitian Kedokteran dan Kesehatan. Salemba Medika; Jakarta.
- Di Gennaro, Francesco, dkk. 2020. Coronavirus diseases (COVID-19) current status and future perspectives: a narrative review. *International journal of environmental research and public health* 17.8: 2690.
- Espallargas, Irene, dkk. 2021. CT imaging of pulmonary embolism in patients with COVID-19 pneumonia: a retrospective analysis. *European Radiology* 31.4: 1915-1922.
- Goudot, Guillaume dkk. 2020. Predictive factor for COVID-19 worsening: insights for high-sensitivity troponin and D-dimer and correlation with right ventricular afterload. *Frontiers in medicine* 7.
- Gonagle dennis mc, james s o'donnell, kassem sharif, paul emery, charles bridgewood immune mechanisms of pulmonary intravascular coagulopathy in covid-19 pneumonia . *lancet rheumatol* 2020 published online may 7, 2020
- Guler, Nil, Fakiha Siddiqui, dan Jawed Fareed. 2020. Is the reason of increased D-dimer levels in COVID-19 because of ACE-2-induced apoptosis in endothelium. *Clinical and Applied Thrombosis/Hemostasis* 26: 1076029620935526.
- Henry BM et al. Hyperinflammation and dearangement of reninangiotensin-aldosterone system in COVID-19: A novel hypothesis for clinically

- suspected hypercoagulopathy and microvascular immunothrombosis.
Clin Chim Acta. 2020;507:167-173.
- Iba Toshiaki , Jerrold H. Levy, Marcel Levi, Jecko Thachil . Coagulopathy in
COVID-19. First published: 18 June 2020
- Icksan, Muljadi. Imejing Pneumonia Covid-19. Pendekatan Praktis bagi
Spesialis Radiologi.Cetakan Pertama. 2020
- Kemendes RI. 2021. Situasi Terkini Perkembangan Novel Coronavirus (Covid-
19). Retrieved November 1, 2021
- Kollias et al. Thromboembolic risk and anticoagulant therapy in COVID-19
patients: emerging evidence and call for action. Br J Haematol.
2020;189(5):846- 847.
- Khalifah et al. COVID-19-induced vascular angiopathy: CTPA signs in
critically ill patients other than acute pulmonary embolism and high lung
opacity score 2021 52:112
- Lang, Min dkk. 2020. Pulmonary vascular manifestations of COVID-19
pneumonia. Radiology: Cardiothoracic Imaging 2.3: e200277.
- Leonard-Lorant, I dkk. 2020. Acute Pulmonary Embolism in COVID-19
Patients on CT Angiography and Relationship to D-Dimer Levels.
Radiology [Internet]; 201561.
- Levi M et al. Coagulation abnormalities and thrombosis in patients with
COVID-19. Lancet Haematol. 2020;7(6):e438-e440.

- Lodigiani et al. Venous and arterial thromboembolic complications in COVID-19 patients admitted to an academic hospital in Milan, Italy. *Thromb Res.* 2020;191:9- 14.
- Mahardhika dkk, 2021. High D-dimer and CRP Levels in an Asymptomatic COVID-19 Patient: A Case Report and Brief Literature Review. *Seminar Nasional Riset Kedokteran 2 (SENSORIK)*
- Meng, Heng, dkk. 2019. CT imaging and clinical course of asymptomatic cases with COVID-19 pneumonia at admission in Wuhan, China. *Journal of Infection* 81.1: e33-e39
- Mohammad, Syed, Aastha Mishra, dan Mohammad Zahid Ashraf. 2019. Emerging role of vitamin D and its associated molecules in pathways related to pathogenesis of thrombosis. *Biomolecules* 9.11: 649.
- Ooi, MWX dkk. 2020. Pulmonary thromboembolic disease in COVID-19 patients on CT pulmonary angiography—Prevalence, pattern of disease and relationship to D-dimer. *European Journal of Radiology* 132: 109336.
- Oualim, Sara, dkk. 2020. Elevated levels of D-dimer in patients with COVID-19: prognosis value. *The Pan African Medical Journal* 35.Suppl 2.
- Oudkerk, Matthijs dkk. 2020. The vascular nature of COVID-19. *The British journal of radiology* 93.1113: 20200718.
- Omar, Suzan Fouad, Rehab Mohammed Habib, dan Abdelghany Mohammed Motawea. 2021. Radiological findings of COVID-19-related

thromboembolic complications. *Egyptian Journal of Radiology and Nuclear Medicine* 52.1: 1-11.

Ortega-Paz Luis dkk. Disease 2019–Associated Thrombosis and Coagulopathy: Review of the Pathophysiological Characteristics and Implications for Antithrombotic Management. *Journal of the American Heart Association* Originally published 24 Nov 2020

Perhimpunan Dokter Paru Indonesia. *Diagnosis dan Tata Laksana COVID-19 di Indonesia*. PDPI. 2020

Provencher, Steeve, François Potus, dan Sébastien Bonnet. 2020. COVID-19 and the pulmonary vasculature. *Pulmonary Circulation* 10.3: 2045894020933088.

Qanadli, Salah D dan David C. Rotzinger. 2020. Vascular abnormalities as part of chest CT findings in COVID-19. *Radiology: Cardiothoracic Imaging* 2.2: e200161.

Rostami, Mehrdad, dan Hassan Mansouritorghabeh. 2020. D-dimer level in COVID-19 infection: a systematic review. *Expert review of hematology* 13.11: 1265-1275.

Şanlı, Deniz Esin Tekcan, dan Düzgün Yıldırım. 2021. A new imaging sign in COVID-19 pneumonia: vascular changes and their correlation with clinical severity of the disease. *Diagnostic and Interventional Radiology* 27.2: 172.

Tsujikawa Tetsuya, dkk 2021, Radiological perspective of COVID-19 pneumonia: The early features and progressive behaviour on high-

- resolution CT. *Journal of Medical Imaging and Radiation Oncology* 65: 208–212
- Wang, Chuanbin, dkk. 2020. Initial CT features and dynamic evolution of early-stage patients with COVID-19. *Radiology of Infectious Diseases* 7.4: 195-203.
- Wu, Jing dkk. 2020. COVID-19 and the pulmonary vasculature. *Pulmonary Circulation* 10.3: 2045894020933088.
- Wichmann et al. Autopsy findings and venous thromboembolism in patients with COVID-19. *Ann Intern Med.* 2020;173(4):268-277.
- Yang, Ran, dkk. 2020. Chest CT severity score: an imaging tool for assessing severe COVID-19. *Radiology: Cardiothoracic Imaging* 2.2: e200047.
- World Health Organization. Coronavirus disease (COVID-19). (2021).
- Yao, Yumeng dkk. 2020. D-dimer as a biomarker for disease severity and mortality in COVID-19 patients: a case control study. *Journal of intensive care* 8.1: 1-11.
- Zhang, Haibo, dkk. 2020. Angiotensin-converting enzyme 2 (ACE2) as a SARS-CoV-2 receptor: molecular mechanisms and potential therapeutic target. *Intensive care medicine* 46.4: 586-590.
- Zhao dkk 2020. Relation Between Chest CT Findings and Clinical Conditions of Coronavirus Disease (COVID-19) Pneumonia: A Multicenter Study
- Zhou, Fei dkk. 2020. Clinical course and risk factors for mortality of adult inpatients with COVID-19 in Wuhan, China: a retrospective cohort study. *The lancet* 395.10229: 1054-1062.

Zhu, Na, dkk. 2020. A novel coronavirus from patients with pneumonia in China, 2019. New England journal of medicine.

Lampiran 1



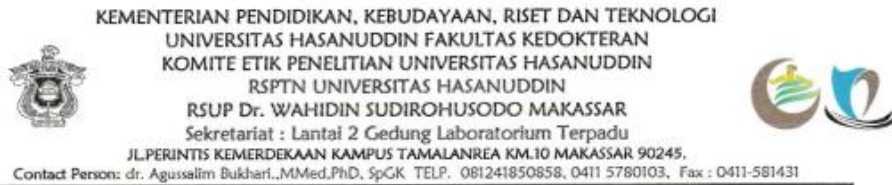

REKOMENDASI PERSETUJUAN ETIK

Nomor : 165/UN4.6.4.5.31/ PP36/ 2022

Tanggal: 7 April 2022

Dengan ini Menyatakan bahwa Protokol dan Dokumen yang Berhubungan Dengan Protokol berikut ini telah mendapatkan Persetujuan Etik :

No Protokol	UH22030150		No Sponsor Protokol	
Peneliti Utama	dr. Alex Danu Puspito		Sponsor	
Judul Peneliti	HUBUNGAN GAMBARAN PENEHALAN VASKULAR PARU DENGAN CT-SEVERITY SCORE DAN NILAI D-DIMER PADA PASIEN TERKONFIRMASI COVID-19			
No Versi Protokol	1		Tanggal Versi	6 April 2022
No Versi PSP			Tanggal Versi	
Tempat Penelitian	RS Dr. Wahidin Sudirohusodo Makassar			
Jenis Review	<input checked="" type="checkbox"/> Exempted <input type="checkbox"/> Expedited <input type="checkbox"/> Fullboard Tanggal		Masa Berlaku 7 April 2022 sampai 7 April 2023	Frekuensi review lanjutan
Ketua KEPK FKUH RSUH dan RSWs	Nama Prof.Dr.dr. Suryani As'ad, M.Sc.,Sp.GK (K)		Tanda tangan	
Sekretaris KEPK FKUH RSUH dan RSWs	Nama dr. Agussalim Bukhari, M.Med.,Ph.D.,Sp.GK (K)		Tanda tangan	

Kewajiban Peneliti Utama:

- Menyerahkan Amandemen Protokol untuk persetujuan sebelum di implementasikan
- Menyerahkan Laporan SAE ke Komisi Etik dalam 24 jam dan dilengkapi dalam 7 hari dan Laporan SUSAR dalam 72 Jam setelah Peneliti Utama menerima laporan
- Menyerahkan Laporan Kemajuan (progress report) setiap 6 bulan untuk penelitian resiko tinggi dan setiap setahun untuk penelitian resiko rendah
- Menyerahkan laporan akhir setelah Penelitian berakhir
- Melaporkan penyimpangan dari prokol yang disetujui (protocol deviation / violation)
- Mematuhi semua peraturan yang ditentukan

Lampiran 2

No	Jenis Kelamin	Umur	Penebalan Vaskular Pulmo		CT-SS	D Dimer
			Intralesi	Extralesi		
1	L	68	2.7	1.7	20	1.17
2	L	25	2.8	1.8	37	0.83
3	P	39	2.0	1.8	3	0.2
4	P	56	2.2	2.0	6	2.76
5	L	28	2.3	2.2	6	0,38
6	P	15	3.4	2.8	40	2.76
7	P	48	2.3	2.1	10	1.83
8	P	70	3.1	2.7	12	0.9
9	P	47	2.3	2.1	3	2.7
10	P	71	3.2	1.9	26	1.09
11	P	25	2.2	1.7	14	1.09
12	L	42	2.5	2.0	6	0.97
13	L	29	2.5	2.1	22	0.4
14	P	26	2.6	1.9	7	0.2
15	L	44	3.3	2.1	18	0.7
16	L	53	1.9	2.0	6	0.8
17	L	47	2.3	1.8	12	0.7
18	L	61	2.0	1.7	10	0.9
19	L	54	2.5	2.0	24	1.6
20	P	53	2.6	2.0	26	1.8
21	L	53	3.6	2.3	38	2.5
22	L	37	2.2	2.1	12	0.8
23	L	61	2.3	2.2	18	1.2
24	L	65	2.3	1.9	20	1.5
25	L	61	2.4	1.8	22	2.3
26	L	38	2.6	2.1	24	2.7
27	L	51	3.2	2.3	32	3.2
28	L	48	3.5	2.8	36	2.4
29	P	47	2.3	2.1	18	2.2
30	P	32	2.4	1.9	20	1.5
31	L	53	3.3	2.6	38	1.7
32	L	74	2.1	1.8	6	2.2
33	P	60	2.5	2.2	15	1.6
34	P	48	2.4	1.9	16	2.3
35	L	46	2.0	1.9	5	1.1
36	L	65	2.7	2.1	21	3.2

No	Jenis Kelamin	Umur	Penebalan Vaskular Pulmo		CT-SS	D Dimer
			Intralesi	Extralesi		
37	P	28	2.2	1.9	3	2.1
38	P	63	2.5	2.3	16	2.2
39	P	66	1.9	1.6	4	3.2
40	L	53	2.7	2.1	20	2.2
41	P	58	2.2	1.8	4	2.5
42	L	59	2.4	2.1	2	0.8
43	L	31	2.2	1.9	4	1.2
44	L	63	2.3	2.1	3	1.5
45	P	59	2.5	2.2	7	2.3
46	P	63	3.6	2.9	40	2.7
47	L	61	3.1	2.3	25	3.2
48	P	58	3.1	2.4	20	2.4
49	L	59	3.5	2.6	30	2.2
50	L	28	2.6	2.3	15	1.5
51	P	61	2.4	2.2	11	1.7
52	L	57	2.3	1.9	10	2.2
53	P	53	2.8	2.5	23	1.6
54	L	34	2.2	1.8	4	2.3
55	P	42	2.4	2.2	20	1.1
56	L	29	1.9	1.7	2	2.2
57	L	27	3.1	2.8	3	0.24
58	P	76	3.7	2.8	34	47.1
59	P	40	3.4	2.9	10	0.45
60	L	72	3.5	2.8	23	2.2
61	P	30	2.3	1.9	3	2.4
62	P	42	2.1	1.5	1	1.5
63	P	50	3.4	2.8	27	1.63
64	L	27	2.4	1.9	14	0.3
65	L	58	2.9	2.5	24	0.69
66	L	36	2.2	1.8	2	1.7
67	L	67	3.2	2.8	24	2.2
68	L	40	2.3	1.8	5	1.6
69	P	47	2.5	2.3	4	1.59
70	L	74	3.2	2.4	20	3.2
71	P	30	2.7	1.8	2	0.21
72	P	69	3.5	3.1	34	2.2

No	Jenis Kelamin	Umur	Penebalan Vaskular Pulmo		CT-SS	D Dimer
			Intralesi	Extralesi		
73	P	40	2.8	2.2	2	1.69
74	L	72	3.6	3.1	20	0.38
75	L	33	2.8	2.2	3	0.23
76	L	62	2.4	2.2	7	1.76
77	L	61	3.4	3.2	24	1.96
78	L	48	3.4	2.8	26	0.91
79	P	48	2.8	1.9	8	0.56
80	L	61	3.0	2.8	24	9.2
81	L	56	3.2	2.6	22	2.4
82	P	55	3.6	2.7	38	1.7
83	L	53	3.8	2.6	30	56.8
84	L	43	2.0	1.8	2	1.5
85	P	39	3.0	1.9	20	1.7
86	L	69	2.3	2.0	3	3.5
87	L	58	2.4	2.2	6	2.4
88	P	70	2.8	2.3	12	0.7
89	P	63	2.2	1.8	6	2.6
90	P	44	2.8	2.5	10	5.6
91	L	51	3.6	2.2	20	1.9
92	L	17	2.4	2.2	3	0.3
93	P	26	2.8	2.1	2	11.9
94	L	53	3.0	1.9	20	0.74
95	P	62	2.8	2.5	10	0.64
96	P	56	3.0	1.9	21	0.79
97	L	39	3.0	1.9	19	0.64
98	P	60	3.7	2.8	38	61.1
99	L	46	2.7	2.4	18	0.55
100	L	58	2.0	1.8	3	0.26
101	L	16	2.2	1.9	16	1.6
102	P	73	3.2	2.2	20	1.63
103	L	28	2.3	2.1	2	25.2
104	L	57	2.5	2.1	8	1.78
105	L	53	3.5	3.1	40	0.89
106	L	46	2.3	1.9	3	2.99
107	P	58	3.6	2.9	35	3.6
108	L	66	2.5	2.1	12	2.48

No	Jenis Kelamin	Umur	Penebalan Vaskular Pulmo		CT-SS	D Dimer
			Intralesi	Extralesi		
109	P	61	2.4	2.2	11	2.55
110	P	55	2.5	2.2	20	5.66
111	P	35	2.1	1.8	2	9.77
112	P	29	2.3	1.9	2	0.98
113	P	60	2.2	1.8	4	2.52
114	L	33	2.5	1.9	2	1.76
115	P	41	2.7	2.1	19	1.96
116	P	63	2.3	2.2	5	0.91
117	L	56	2.1	1.9	1	0.56
118	L	37	2.3	2.0	1	9.2
119	P	55	2.2	1.9	10	2.4
120	P	65	2.5	2.0	12	1.7
121	L	41	2.4	2.0	5	56.8
122	P	43	2.1	1.9	1	1.5
123	P	30	2.1	2.0	4	1.7
124	P	58	2.2	1.9	3	3.5
125	L	49	2.3	1.8	7	2.4
126	L	46	2.6	2.0	12	0.7
127	P	73	2.5	2.3	20	2.6
128	L	66	2.8	2.3	35	5.6
129	P	48	2.7	2.5	10	1.9
130	P	59	2.2	2.1	10	0.3
131	P	64	2.5	2.2	20	11.9
132	L	47	2.3	2.2	5	0.74
133	P	37	2.4	1.9	2	0.64
134	P	35	2.3	1.9	2	0.7
135	L	24	2.3	1.8	1	2.6
136	L	54	3.3	2.6	35	5.6
137	L	58	3.0	2.7	30	1.9

LAMPIRAN 3

CURRICULUM VITAE

A. Data Pribadi

Nama : dr. Alex Danu Puspito
Tempat/Tanggal Lahir : Palangka Raya, 27 Juli 1978
Alamat : Rusunawa 1 Unhas Blok B512.
Jln. Perintis Kemerdekaan Km 11,
Tamalanrea. Kota Makassar
Agama : Kristen Protestan

B. Riwayat Pendidikan

- SD : SD Katholik St Don Bosco Palangka Raya 1990
- SMP : SMP Katholik St Paulus Palangka Raya 1993
- SMA : SMAN -2 Palangka Raya 1996
- Strata-1 (Pendidikan Dokter) : Fakultas Kedokteran Universitas Kristen Maranatha angkatan 1996, lulus tahun 2005
- Program Pendidikan Dokter Spesialis-1 : Departemen Radiologi Fakultas Kedokteran Universitas Hasanuddin Periode Juli 2017

C. Riwayat Pekerjaan

- PNS RSUD dr Doris Sylvanus Palangka Raya, tahun 2013-sekarang

D. Riwayat Keluarga

- Ayah : FX Bambang SL (Alm)
- Ibu : Noratie Bundu Tumon
- Saudara Kandung : Susan Erynorsanty
Bambang Wijanarko

- Istri : Andreni Memberlevana Tidja SE
- Anak : Noel Timothy Sudiro
Daniel Ivander Sudiro
Ben Keneth Sudiro
Gwen Catherine Sudiro

E. Karya Ilmiah/Artikel yang telah dipublikasikan

-

F. Makalah pada Seminar/Konferensi Ilmiah Nasional

Mayer-Rokitansky-Küster-Hauser Syndrome pada Perempuan 22 tahun
PIT Bandung, 26-27 Februari 2021