Treatment of skeletal class III malocclusions with a combination of orthodontic treatment and orthognathic surgery

Eddy H. Habar,*1 Muhammad Ruslin2

Abstract

Objective: This article discusses a case reports of skeletal class III malocclusions treated with fixed orthodontic appliances and orthognathic surgery.

Methods: Female patients aged 16 with complaints of crossbite in the anterior region and facial aesthetics. The objective examination showed ectostem teeth at 13, peg shaped teeth at 12, agenesi at 22 and

diastema in teeth 34-35. The mandible looks forward.

Results: Orthodontic treatment with fixed orthodontic appliances to straighten teeth in the dental arch then orthognathic surgery was performed to correct advanced of mandibular jaw.

Conclusion: Maximum results are obtained by interdisciplinary treatment between orthodontist and oral surgeon.

Keywords: Class III, Orthodontic treatment, Orthognathic surgery

Cite this Article: Habar EH, Ruslin M. 2020. Treatment of skeletal class III malocclusions with a combination of orthodontic treatment and orthognathic surgery. Journal of Case Reports in Dental Medicine. 2(2): 40-42. DOI: 10.20956/jcrdm.v2i2.116

¹Department of Orthodontic, Faculty of Dentistry, Hasanuddin University, Makassar, Indonesia

²Department of Oral and Maxillofacial Surgery, Faculty of Dentistry, Hasanuddin University, Makassar, Indonesia

Introduction

Skeletal Class III malocclusion are complex skeletal relationships that have abnormalities and are difficult to correct. The incidence of this malocclusion in the caucasoid race is around 5 percent. Etiology is generally influenced by genetic factors. Treatment made to improve function and aesthetics. This requires a combination of orthodontic treatment and orthognathic surgery.^{1,3}

Patients with skeletal class III malocclusion usually show abnormalities in the jaw relationship and the teeth interdigitation. Common cephalometric values include short anterior cranium base length, small SNA angle, inclination of the anterior maxilla incisor teeth, inclination of anterior mandible incisor teeth, and 1/3 length of the lower face. The anterior tooth relation has a crossbite. Variations in skeletal class III malocclusion abnormalities can be as a retrusive maxilla, prognathism of mandible or both (combination). There is a pattern where the mandibular rotation is towards the back and overgrowth in the vertical direction (Long Face Syndrome).^{2,4}

In the case of skeletal class III malocclusion, good care planning is needed. Integrated treatment involving various fields of science and specialization as well as collaboration with patients is the key to successful care. Patients usually complain of discomfort in terms of appearance, but usually also followed by disruption of chewing and speech functions and disorders of the temporo mandibular joints.^{3,6}

The purpose of this paper is to describe the treatment of patients with skeletal class III malocclusion in combination with orthognathic surgery treatment.

Case Report

A 16-year-old female patient presents with complaints of anterior crossbite and facial aesthetic appearance which greatly disrupts self-confidence. The patient wants to improve the relation of his front teeth and improve the aesthetic appearance of his face figure 1.

On extra oral examination found concave face profile form. From the lateral aspect, the lower lip appears more advanced than the upper lip. On intra oral examination figure 2, the maxillary teeth 13 appear which are ectostem, tooth 12 which is peg shaped, tooth 22 which is agenesis. In the lower jaw there are rotations in teeth 32, 32, 41 and 42 and diastema between teeth 34-35. The maxillary median line shifts to the right. Moderate patient oral hygiene.

From cephalometry analysis it is known that SNA = 79, SNB = 82, ANB = -3 and mandibular length = 106mm. On functional examination there are no abnormalities. Normal TMJ has no clicking or pain. Analysis of the study model shows the relationship of left and right molar are mesiocclusion. Negative open bite, negative overjet distance. The median line shifts to the right by 2 mm figure 3.

*Correspondence to: eddyorto@gmail.com

Received: 27 Desember 2019 Revised: 15 February 2020 Accepted: 26 March 2020 Available Online 1 May 2020

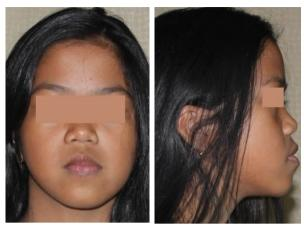

Figure 1 Profile photo before treatment

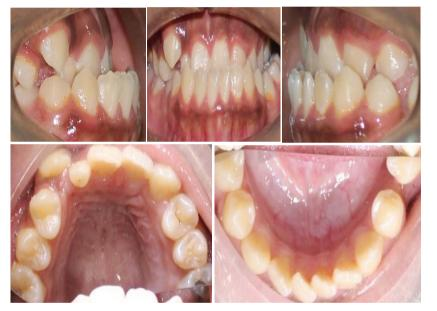

Figure 2 Intra oral photographs before treatment

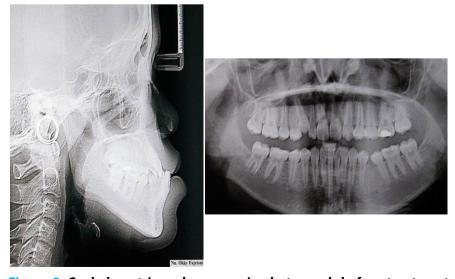

Figure 3 Cephalometric and panoramic photograph before treatment

Diagnosis

The diagnosis in patients is class III skeletal malocclusion accompanied by tooth ectostem 13 and agenesis 22.

Treatment Plan

This patient was treated using a 0.018 slot edgewise bracket. In the upper jaw, widening the arch by inserting all the teeth into the arch and replacing agenesis teeth with artificial teeth. In the lower jaw, closure of all diastema to reduce the size of the arch. After all the stages, both aligning and leveling using 0.014 niti wire to ss 0.016x0.022 wire are done and the teeth are well and proceed continued with orthognathic surgery.

Treatment

Orthodontic treatment begins with the installation of brackets on all teeth. In the upper jaw, the ectostem 13 teeth are inserted into the arch and the agenesis 22 teeth, opening the space by using an open coil spring to get the space that will later be fitted with artificial teeth. The space is opened up to the size of the actual tooth 22 size.

In the lower jaw, derotations were performed on teeth 32, 31, 41 and 42 and the closure of the diastema space in the 34-35 region. Results of cephalometry analysis after treatment obtained SNA = 82, SNB = 80, ANB = 2 and mandibular length = 101. After all the teeth in both the maxilla and mandible were corrected, the treatment was continued with orthognathic surgery to reduce the mandible by 5mm to achieve good interdigitation between maxillary and mandibular teeth.

Treatment Result

After treatment, satisfactory results were obtained, where all the teeth were in the arch and the agenesis teeth had been replaced with artificial teeth. All rotated teeth have been corrected and all diastema closed. Interdigitation of the teeth between the upper and the lower jaw has been corrected where the overjet is normal.

Diagnosis

The combination treatment beetwen orthodontic and orthognathic surgery treatments that include facial and jaw surgery figure 4. This is to overcome severe dentofacial abnormalities, also skeletal bone abnormalities. The right time to perform orthognathic surgical treatment is when bone growth has ended, this is to minimize changes that may occur after surgery.^{4,7}

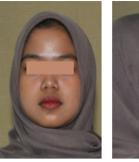

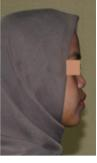

Figure 4 Profile photo after orthogenatic surgery

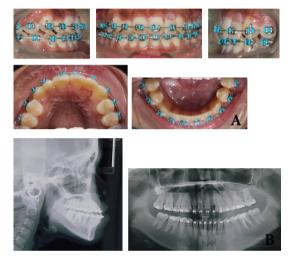

Figure 5 A. Intra oral photographs after orthogtnatic surgery, B. Cephalometric and panoramic photograph after orthogtnatic surgery

Cooperation between orthodontists and oral surgeons is needed in treating this type of patient. Good cooperation needs to be established from the beginning, starting from the determination of diagnosis and treatment plan should be established together. In this case, a joint diagnosis and treatment plan was determined. Specifically for orthognathic surgery plans, the final occlusion condition, wafer design, type of surgery, whether single or double jaw, early surgery or late surgery and how much lower jaw will be reduced. 5.6.8

After surgery, the patient returns to continue his orthodontic treatment to achieve good interdigitation between the maxillary and mandibular teeth and obtain stability result of the end of treatment figure 5A and figure 5B.

Conclusion

Patients with skeletal class III malocclusion abnormalities are generally treated with a combination

of orthodontic treatment and orthognathic surgery. A thorough evaluation is needed, both intra and extra oral evaluation, in the context of the consideration of orthognathic surgery to get maximum treatment results. 9-12

Aknowledgment

None.

Conflict of Interest

The authors report no conflict of interest.

- Proffit WR, Fields HW, Sarver DM. Contemporary treatment of dentofacial deformity. St. Louis: Mosby; 2003.
- Miloro M. Peterson's principles of oral and maxillofacial surgery, People's Medical Publishing House, Shelton Conn, USA, 2nd ed, 2011.
- Bailey LT, Cevidanes LH, Proffit WR. Stability nand predictability of orthognatic surgery. Am J Orthod Dentofacial Orthop. 2004. 126(3): 273-77.
- Eisenhauer SA, Lux CJ, Schuster G. Treatment decision in adult patients with class III malocclusion: Orthodontic therapy or orthognathic surgery

 Am J Orthod Dentofacial Orthop. 2002;122:27 37.
- Rabie AB, Wong RW, Min GU. Treatment in borderline class III malocclusion: Orthodontic camouflage (extraction) versus orthognathic surgery. Open Dent J. 2008;2:38 48
- Johnston C, Burden D, Kennedy D, Harradine N, Stevenson M. Class III surgical orthodontic treatment: A cephalometric study. Am J Orthod Dentofacial Orthop. 2006;130:300 9
- Busby BR, Bailey LJ, Proffit WR, Phillips C, White RP Jr. Long term stability of surgical class III treatment: A study of 5 year postsurgical results. Int J Adult Orthodon Orthognath Surg. 2002;17: 159.
- Pawinru AS. Angulation change of the third molar tooth in orthodontic treatment. J Dentomaxillofac Sci 2017;2: 40-45
- Van-Baara GJC, Ruslin M, Van-Eijnattena M, et al. 3D assessment of damaged bicycle helmets and corresponding craniomaxillo-mandibular skull injuries: A feasibility study. Injury 2017;48: 2872-2878.
- Ruslin M, Dekker H, Tuinzing DB. Assessing the need for a protocol in monitoring weight loss and nutritional status in orthognathic surgery based on patients experiences. J Clin Exp Dent 2017;9: e272-e275.
- Ruslin M, Forouzanfar T, Astuti IA, et al. The anthropological aspects of dentofacial deformities: A comparison between Indonesian and Dutch cohorts. J Dentomaxillofac Sci 2014;13: 48-54.
- Ruslin M, Astuti IA, Tuinzing DB. Management of skeletal class II disgnatization with bilateral sagittal split osteotomy.
 J Dentomaxillofac Sci 2010;9: 69-77. (In Indonesia)



This work is licensed under a Creative Commons Attribution