

Article



1

2

3

4

5

6

30

31

# RETINAL NERVE FIBER LAYER CHANGES AFTER INTRA-OCULAR SILICONE OIL TAMPONADE IN RHEGMATOG-ENOUS RETINAL DETACHMENT

# Fitri Annur Chikmah<sup>1,2</sup>, Andi Muhammad Ichsan<sup>1,2,3\*</sup>, Itzar Chaidir Islam<sup>1</sup>, Joko Hendarto<sup>2,4</sup>, Habibah Setyawati Muhiddin<sup>1,2,3</sup>, Budu<sup>1,2,3</sup>

<sup>1</sup>Ophthalmology Department, Faculty of Medicine, Hasanuddin University, Makassar, Indonesia <sup>2</sup>Hasanuddin University Hospital, Makassar, Indonesia <sup>3</sup>JEC Orbita, Makassar, Indonesia

<sup>4</sup> Public Health Medicine Department, Faculty of Medicine, Hasanuddin University, Makassar, Indonesia \*Correspondence: am\_ichsan@med.unhas.ac.id; Tel.: +6281342280880

Abstract: Rhegmatogenous retinal detachment (RRD) is a serious and emergency condition that 12 may cause visual disturbance. Treatment include pars plana vitrectomy with tamponade such as 13 intraocular gas or silicone oil (SO). In many countries, silicone oil is still favorable compared to 14intraocular gases as intraocular tamponade for reattachment of retinal detachment surgery. The ap-15 plication provides a higher anatomical success rate, especially in cases of proliferative vitreoreti-16 nopathy (PVR) that were previously considered untreatable. Objective assessment of the retinal 17 nerve fiber layer (RNFL) using optical coherence tomography (OCT) in the eye with silicone oil 18 tamponade is a challenge because of the limitations and difficulties in taking images. This study 19 aims to assess RNFL thickness changes in rhegmatogenous retinal detachment patients using SO 20 tamponade and subsequent its removal that conducted on a total of 35 postoperative RRD patients. 21 Central macular and RNFL thickness, as well as best-corrected visual acuity (BCVA) were recorded 22 at the time of tamponade and after removal of SO on 1 week, 4, and 8 weeks respectively. The results 23 showed that the changes in RNFL thickness were significantly decreased in the group of ≤6 month, 24 especially in the superior and inferior quadrants, and BCVA increased after SO removal (p<0.05). 25 Central macular thickness was significant (p=0.02) at the end of the visit. Improved visual acuity is 26 associated with decreased of RNFL and central macular thickness after SO removal. 27

Keywords:Silicone oil tamponade, rhegmatogenous retinal detachment, retinal nerve fiber layer,28central macular thickness.29

**Citation:** To be added by editorial staff during production.

Received: date Accepted: date Published: date

**Publisher's Note:** MDPI stays neutral with regard to jurisdictional claims in published maps and institutional affiliations.



**Copyright:** © 2022 by the authors. Submitted for possible open access publication under the terms and conditions of the Creative Commons Attribution (CC BY) license (https://creativecommons.org/license s/by/4.0/).

#### 1. Introduction

Rhegmatogenous retinal detachment (RRD) is the separation of neurosensory layer 32 retina from the retinal pigmen epithelium (RPE) with full thickness break in the retina. In 33 most cases, these breaks are brought about by vitreous traction on the retina, which also 34 makes it possible for fluid to accumulate in the subretinal region.<sup>1</sup> This pathologic condi-35 tion is devastating and need for immediate treatment as it may result vision loss. The 36 number of cases with a prevalence of 1 in 10,000 cases per year.<sup>2</sup> Age, gender, history of 37 cataract surgery, and myopic status are all variables that might increase the likelihood of 38 developing rhegmatogenous retinal detachment. There is an increased risk of RRD in my-39 opic patients by a factor of ten for every three dioptres. In Asia, the rate of high myopia 40 among school-aged children is as high as 80%.<sup>3</sup> The risk of RRD varies not just by myopic 41 status but also male gender and race Caucasian and Asians having a relatively higher risk 42 than other groups.<sup>4</sup> 43

44

45

The treatment of RRD including surgery of pneumatic retinopexy (PnR), scleral 46 buckling (SB), and pars plana vitrectomy (PPV). Pneumatic retinopexy is a non-incisional, 47 minimally invasive surgical surgery that was initially reported by Rosengren in 1938.<sup>5</sup> It 48 is used to cure rhegmatogenous retinal detachment with the location of superior breaks. 49 In PnR, the fundamental surgical processes include retinopexy of retinal break by using 50 cryotherapy or laser photocoagulation, intraocular gas injection either before or after ret-51 inopexy, and the maintenance of an appropriate head position for the required amount of 52 time following surgery.6,7 53

Scleral buckling is a surgical procedure that repairs retinal breaks and reduces vitre-54 ous stress on retinal tears. Since the 1950s, SB has been used as either the primary or sec-55 ondary treatment for RRD repair. This approach was inspired by Jules Gonin's 8, and until 56 now SB is still the choice of option the treatment for phakic eyes with localized RRD ac-57 companied with small anterior holes or retinal dialysis, especially when the sign of pro-58 liferative vitreoretinopathy (PVR) is not present. The buckle creates a depression in the 59 sclera, to reattach the retinal separation of the neurosensory retinal (NSR) layer to the ret-60 inal pigmen epithelium (RPE). The surgery is based on two key principles: the closing of 61 retinal tears and the creation of a lasting chorioretinal adhesion.<sup>9</sup> Both of these principles 62 are essential to the success of the operation. It has been shown that scleral buckling pro-63 vides better morphological and functional results in phakic eyes when compared to vitrec-64 tomy, when the separation is simple or relatively less complicated.<sup>10,11</sup> 65

In some circumstances, RRD are associated with vitreous opacities that obscure the 66 retinal view, giant retinal breaks, posterior retinal breaks that cannot be easily reached by 67 buckling or any related condition with vitreoretinal traction that cannot be relieved by 68 SB.12 In cases of retinal detachment requiring PPV, tamponade agents such as intraocular 69 gases or silicone oils (SO) are used to restore intraocular volume and apply surface tension 70 to the entire detached retinal surface.<sup>13</sup> In contrast to PnR, which makes use of intraocular 71 gases that are not diluted and expand, tamponade in PPV is typically achieved by com-72 pletely filling the vitreous cavity with non-expanding gases that have been diluted in air 73 at isovolumetric concentrations (for example, 20% SF6 or 14% C3F8). This is done in order 74 to prevent the vitreous cavity from being displaced. 14,15 75

The application of SO provides a higher anatomical success rate, especially in cases 76 of PVR that were previously considered untreatable.<sup>16,17</sup> SO must displace retinal aqueous 77 humor to work as an internal tamponade. This function depends on four physical param-78 eters, including specific gravitation, buoyancy, interfacial tension, and viscosity.<sup>18</sup> Silicone 79 oil floats in vitreous cavity because the specific gravity is 0.97, its bubbles' surface tension 80 may change after injection into the eye. Higher viscosity silicone oils may emulsify less. 81 In the vitreous cavity, buoyancy and gravity operate on an intraocular tamponade agent 82 that presses against the retina as downward force. Moreover, the interfacial tension is the 83 interaction between two immiscible chemicals, such silicone oil and aqueous humor. Cur-84 rent silicone oils have viscosities ranging from one thousand (MW 37 kDa) to five thou-85 sand cSt (MW 65 kDa).18,19 86

A study of SO tamponade in rabbit eyes showed a significant reduction in myelinated optic nerve fibers. Human and animal studies report silicone oil migration to ocular tissues, including the optic nerve, and macrophage-mediated inflammatory responses. The objective assessment of retinal nerve fiber layer (RNFL) in the eyes with intraocular SO tamponade is difficult due to imaging limitations. Optical coherence tomography 91 (OCT) is a non-contact and non-invasive technology used to describe and monitor retinal
 layers and optic nerve morphology. It can detect retinal nerve tissue loss by quantitatively
 measuring RNFL thickness at high resolution.<sup>20–23</sup> Meanwhile, recent advances in vitre oretinal surgery have improved surgical outcomes.<sup>24</sup> Various factors including the height
 of the macular detachment and outer retinal subfoveal changes, have been evaluated for
 visual acuity outcomes in RRD.<sup>25</sup>

This study aims to assess the retinal nerve fiber layer thickness changes, intraocular98pressure and central macular thickness, and their correlation with best corrected visual99acuity outcome in rhegmatogenous retinal detachment patients using silicone oil tamponade and subsequent its removal.100

102

103

### 2. Materials and Methods

This study was a prospective cohort study that conducted at Hasanuddin University Hospital and JEC-ORBITA eye clinic, Makassar, Indonesia, to evaluate the changes in retinal nerve fiber layer thickness and central macular thickness in patients of rhegmatogenous retinal detachment using intraocular tamponade silicone oil and after its removal. 107

A total of 35 patients fulfilled the inclusion criterias and underwent pars plana vitrec-108 tomy followed by silicone oil as intraocular tamponade. The range of patient age was 15 109 - 60 years old as well as willing to participate in the study and signed the informed con-110 sent. Meanwhile, the exclusion criterias were the presence of macular abnormalities such 111 as epiretinal membrane (ERM), macular hole, and all cases requiring internal limiting 112 membrane (ILM) or ERM peeling, glaucomatous optic neuropathy, and non-cooperative 113 patients. Others with a history of ocular trauma and retinal vascular disease were also 114 excluded. Patients are declared dropouts when they did not follow up according to the 115 time schedule and experienced retinal redetachment after the removal of silicone oil. 116

The silicone oils used were SO 1300 and 5000 cSt with the duration of intraocular 117 tamponade ranging from 3 to 12 months. Silicone oil removal was performed when com-118 plete retinal attachment status was achieved or there were any signs of silicone oil emul-119 sification. All patients who fulfilled the inclusion criterias were examined for visual acu-120 ity, anterior segment of the eye, intraocular pressure, indirect funduscopy, and OCT (Hei-121 delberg engineering, HRA OCT Spectralis®) for the examination of RNFL and CMT using 122 three circular scans with a diameter of 3.4 mm for each eye, as well as macula. This exam-123 ination was carried out serially before removal (group 1) and after SO removal in 1 week 124 (group 2), 4 weeks (group 3), and 8 weeks (group 4). All results were recorded and ana-125 lyzed using paired t-test and repeated ANOVA followed by post-hoc Bonferroni test, sig. 126 p<0.05. 127

128

#### 3. Results

The mean difference in retinal nerve fiber layer thickness, central macular thickness, 130 intraocular pressure, and best corrected visual acuity before and after SO removal is shown in table 1. In figure 1, the data was divided based on intraocular tamponade SO duration ( $\leq 6$  months and >6 months). Statistical analysis found that there were significant difference between RNFL thickness  $\leq 6$  months in the areas of superior (p<0.001) and temporal (p<0.001), CMT  $\leq 6$  months (p<0.001), and BCVA measurements  $\leq 6$  and >6 months (p<0.001). Therefore, a post-hoc analysis was performed on RNFL thickness, CMT, and 136

BCVA based on the duration of silicone oil was displayed in table 2. Moreover, the correlation of significant value of RNFL (superior and temporal) thickness and CMT with137BCVA was shown in figure 2.139

Variables	Pre SO removal	1 wk	4 wk	8 wk	p-value	
	Fre 50 removal	Post SO removal	Post SO removal	Post SO removal		
RNFL (µm)						
Inferior	$154,31 \pm 44,05$	$142,23 \pm 38,46$	138,34 ± 35,66	$139,69 \pm 36,38$	0,17	
Superior	139,31 ± 34,71	$142,86 \pm 42,86$	128,91 ± 27,16	121,94 ± 25,47	<0,001*	
Nasal	98,97 ± 34,50	$91,37 \pm 28,54$	89,77 ± 32,79	90,40 ± 31,43	0,34	
Temporal	$109,20 \pm 44,92$	$109,43 \pm 42,85$	102,11 ± 31,79	97,86 ± 31,23	0,02*	
CMT (µm)	$265,91 \pm 20,01$	269,46 ± 18,52	$263,14 \pm 22,14$	257,14 ± 22,17	<0,001*	
IOP (mmHg)	$14,94 \pm 2,74$	$14,46 \pm 2,72$	$14,06 \pm 2,51$	$14,06 \pm 2,87$	0,08	
BCVA (LogMAR)	$0,75 \pm 0,33$	$0,69 \pm 0,29$	$0,61 \pm 0,29$	$0,58 \pm 0,27$	<0,001*	

Table 1. The mean difference in best corrected visual acuity, intraocular pressure, central macular thickness, and retinal nerve	141
fiber layer thickness between pre and post silicone oil removal.	142

Description: IOP: Intraocular pressure; BCVA: Best corrected visual acuity; \*sig., p<0.05

SO: Silicone oil; OCT: Optical coherence tomography, LogMAR: Logarithm of the minimum angle of resolution; RNFL: Retinal nerve 144 fiber layer; CMT: Central macular thickness. 145

Based on the table 1, it can be seen that RNFL thickness were significantly decreased at 4 and 8 weeks after SO removal (p<0.05). Similar result was found in CMT that the thickness of central macular was significantly decreased post SO removal (p<0.001). The IOP did not show any significant difference between pre- and post SO removal (p>0.05). 149 Meanwhile, BCVA showed increased value after SO removal (p<0.001). 150

151

143

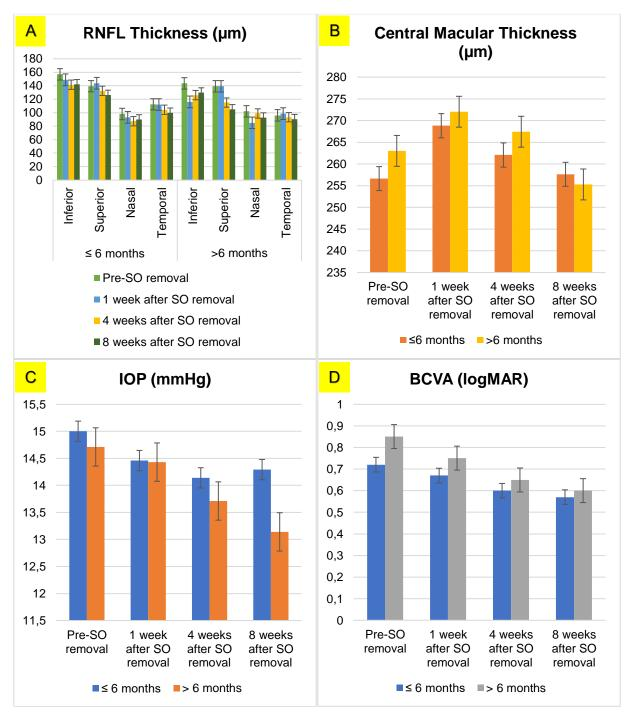

Figure 1. Average value of (A) RNFL thickness, (B) CMT, (C) IOP, and (D) BCVA based on duration of use SO on measurement 153 time of pre and post silicone oil removal in rhegmatogenous retinal detachment patients. 154

Table 2. Post-Hoc analysis on best corrected visual acuity, central macular thickness, retinal nerve fiber layer thickness based on155the duration of silicone oil, and central macular thickness on best corrected visual acuity in rhegmatogenous retinal detachment156patients157

¥7			Mary Difference		95%	6 CI
Variables	Gro	oup	Mean Difference	p-value	Lower	Upper
		2	0,04	0,57	-0,03	0,12
	1	3	0,11	<0,001*	0,04	0,19
BCVA		4	0,14	<0,001*	0,06	0,23
≤6 mos group	2	3	0,07	0,04	0,00	0,14
	Z	4	0,10	<0,001*	0,02	0,17
	3	4	0,02	0,37	-0,01	0,07
		2	0,10	0,90	-0,13	0,34
	1	3	0,19	0,01*	0,04	0,35
BCVA		4	0,25	0,07	-0,02	0,52
>6 mos group	2	3	0,09	0,39	-0,06	0,25
	2	4	0,14	0,08	-0,01	0,31
	3	4	0,05	1,00	-0,11	0,21
		2	-2,17	1,00	-14,63	10,27
	1	3	4,57	1,00	-9,25	18,39
CMT		4	9,03	0,43	-4,70	22,77
>6 mos group	2	3	6,75	0,15	-1,40	14,90
	2	4	11,21	0,04*	0,26	22,16
	3	4	4,46	0,57	-2,91	11,84
		2	8,25	0,06	-0,53	17,03
	1	3	15,57	0,04*	0,76	30,38
RNFL Superior		4	14,85	0,02*	2,00	27,70
<6 mos group	2	3	7,32	0,16	-3,13	17,78
	2	4	6,60	0,19	-3,50	16,72
	3	4	-0,71	0,87	-9,56	8,13
		2	-4,42	1,00	-13,53	4,67
	1	3	7,00	1,00	-7,54	2154
RNFL Temporal		4	13,17	0,05*	-0,30	26,65
<6 mos group		3	11,42	0,19	-2,96	25,82
	2	4	17,60	0,01*	3,06	31,15
	3	4	6,17	0,03*	0,25	12,10

Group 1: Pre-SO removal; Group 2: 1 week post SO removal; Group 3: 4 weeks post SO removal; Group 4: 8 weeks post SO removal. Post-hoc test (Bonferroni), \*sig., p<0.05.

Table 2 shows post-hoc analysis of best corrective visual acuity, central macular thickness, and retinal nerve fiber layer162thickness, there are significant difference among groups with group 4 (8 weeks post SO removal) was the most significant163improvement in all variables (p<0.05).</td>164

159 160

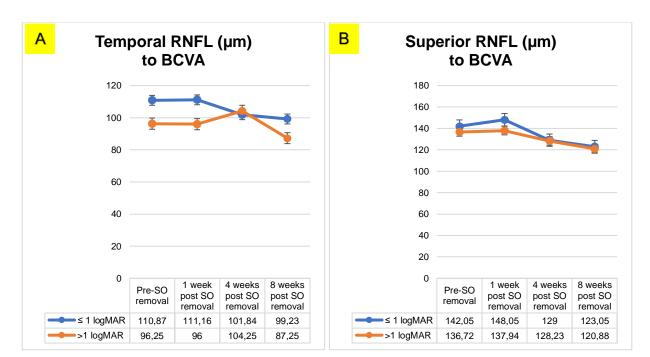

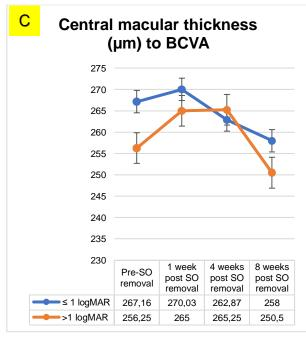

167

Figure 2. (A)Temporal RNFL thickness, (B) Superior RNFL thickness and (C) Central Macular thickness to BCVA in rhegmatog-<br/>enous retinal detachment patients pre- and post SO removal.168169

Figure 2 shows the relationship between retinal nerve fiber layer thickness and CMT with BCVA. In Figures 2A and 2B it can170be seen that there is a decrease in the thickness of the retinal nerve fiber layer both on the superior and temporal sides before and171after SO removal. Similar results were also shown by the comparison of CMT and BCVA (2C) that macular thickness decreased with172the duration of follow-up.173

174

165 166

#### 4. Discussion

In this study, the viscosity of silicone oil that mostly used were SO 1,300 cSt for the primary reattachment surgery and 5,000 cSt for the redetachment patients. It is similar with a study by Soheilian et al (2006) reported that the use of SO 5,000 cSt was associated with a high incidence of retinal redetachment after SO removal.<sup>26</sup> A study by Kartasasmita et al. (2017) found that SO 1,000 emulsified more than SO 5,000.<sup>27</sup> A retrospective study by Scott et al (2006) on 325 eyes with complex retinal detachment with anatomic success rates and visual acuity had no significant difference between SO 1,300 and 5,000 cSt.<sup>28</sup>

In this study, the mean BCVA before silicone oil removal was 0.75 LogMAR, but 184 afterward it improved to 0.69, 0.61, and 0.58 at 1, 4, and 8 weeks post SO removal respec-185 tively. Similar results were found by Selim et al. (2019), who assessed BCVA before and 8 186 weeks after removal, the BCVA was 0.05 dec and 0.05-0.8 dec, consecutively.<sup>29</sup> A study by 187 Nassar et al. (2019) also reported that 6 months or >6 months of SO application affected 188 BCVA. Increased of IOP may damage the fovea through mechanical stress, and can caused 189 loss of outer nuclear layer cell bodies. Increased IOP may mechanically stress the fovea, 190 causing outer nuclear layer cell body loss. Thus, this drop in IOP may have improved 191 retinal sensitivity. In a recent macula-on retinal detachment research, higher IOP during 192 SO endotamponade was the biggest risk factor for vision loss.<sup>30</sup> Abu Al Naga et al. (2019) 193 and Ghada et al (2019) reported BCVA improves 4 weeks after removal by 1.06-2.1 folds 194 higher (p<0.05) and the mean IOP before and after 4 weeks of removal were 20.18 mmHg 195 and 14.18 mmHg (p=0.025).31 196

Our study found that IOP was not Similar result was reported by Nassar et al (2019), 197 Increased of IOP may damage the fovea through mechanical stress, and can caused loss 198 of outer nuclear layer cell bodies. Increased IOP may mechanically stress the fovea, caus-199 ing outer nuclear layer cell body loss. Thus, this drop in IOP may have improved retinal 200 sensitivity. In a recent macula-on retinal detachment research, higher IOP during SO en-201 dotamponade was the biggest risk factor for vision loss significantly different at pre- and 202 post SO removal (p=0.08). This result is similar to the study by Brănișteanu et al (2017) 203 that report of a decrease in IOP post SO removal.<sup>32</sup> 204

Saleh et al (2020) reported a different result which IOP was significantly increased 205 from the baseline value when using endotamponade, from 15±5 mmHg to 20±11 mmHg 206 (p<0.001). However, after removal, it significantly reduced to 15±6 mmHg at the last visit 207 with p<0.001.<sup>33</sup> Several reports also showed that the first sign of SO emulsification can be 208 found within the first 3 months postoperatively, or even 4 weeks after endotamponade. 209 Due to a large number of cases of SO emulsification within 1 year, the consensus recom-210 mended that removal must be carried out within this time interval.<sup>32,33</sup> The mean IOP for 211 all age groups and duration of SO application did not affect pre-removal measurements 212 or follow-up. According to Issa et al (2020), who studied post- SO removal complications, 213 IOP pre-removal was 15.7±5.1 mmHg and decreased to 15.0±5.8 mmHg at the second 214 month of follow-up. Jawad et al (2016) observed changes in IOP during SO tamponade 215 and after removal. The mean of IOP measurements in pre-SO removal was 27.35±9.20 216 mmHg, but it decreased to 16.10±14mmHg after 6 months.<sup>34-36</sup> 217

In this study, the mean of CMT was  $265.91\pm20.01 \ \mu\text{m}$ . In the first week post- SO removal, it was  $269.46\pm18.52 \ \mu\text{m}$ , then gradually decreased to  $263.14\pm22.14 \ \mu\text{m}$  and  $219 \ 257.16\pm22.17 \ \mu\text{m}$  after 4 and 8 weeks. Dugyu et al. (2021) reported that there was an increase in CMT values after 1 month SO removal. This is presumably associated with inflammation and the incidence of central macular edema (CME). The inflammatory 222 response to SO tends to continue until post SO removal. The CMT area reduces as the decreases of inflammatory response, and this will in turn improve the visual acuity.<sup>37</sup> 224

Because of the wide disparity in CMT values depending on several factors such as 226 age, gender, and ethnicity, it is possible to get more consistent findings by comparing the 227 CMT values of both eyes belonging to the same person.<sup>38</sup> Following tamponade with sili-228 cone oil, Bae et al. (2019) found that the structure of the participants' macular tissue was 229 altered in 46 patients. Epiretinal membrane (26.1% of cases), cystoid macular edema 230 (19.6% of cases), and a decrease in the thickness of the central macular area were changed 231 that occurred in the retinal structure. Once the silicone oil was removed, these alterations 232 were able to be recovered.39 233

In the most recent study conducted by Rabina et al. (2020) that reported 41 patients, 234 showed a temporary decrease in retinal thickness, particularly in the inner retinal layers. 235 However, after the silicone oil was removed from their eyes, these patients' retinas regained the thickness levels of the healthy structure.<sup>40</sup> Another study that included 10 people and their eyes found that a tamponade of silicone oil caused the fovea to become flatter. Following the removal of the silicone oil, the phenomenon reverted, and the fovea reclaimed the thickness as it had before to the operation.<sup>38</sup> 240

The thickness of the subfoveal choroidal layer and the retinal layer both reduced noticeably as a result of the SO tamponade. According to the findings of study conducted by Kheir WJ et al. (2018), CMT levels dropped when the SO tamponade was applied, but they increased when the SO was withdrawn. Nevertheless, these changes did not reach the level of statistical significance (p = 0.44).<sup>42</sup> In addition, the inner retinal layers were shown to be much thinner in the presence of SO tamponade in comparison to healthy eyes in two separate tests that were carried out by Purtskhvanidze et al. and Caramoy et al.<sup>43,44</sup> 247

During tamponade, the RNFL thickness was measured and continuously evaluated 248 until 8 weeks after SO removal. After 8 weeks of removal, the RNFL thickened in the nasal 249 quadrant from  $98,97 \pm 34,50 \ \mu m$  to  $90,40 \pm 31,43 \ \mu m$ , in the temporal area  $109,20 \pm 44,92 \ \mu m$ 250 to 97,86  $\pm$  31,23 $\mu$ m, in superior area 139,31  $\pm$  34,71  $\mu$ m to 121,94  $\pm$  25,47 $\mu$ m and in the 251 inferior area  $154,31 \pm 44,05 \ \mu m$  to  $139,69 \pm 36,38 \ \mu m$ . In this study, superior and temporal 252 nerve fiber layer thickness was significantly decreased at the 8 weeks after SO removal 253 (p<0.001). Takkar et al. (2018) reported similar results, with the temporal quadrant had the 254 lowest mean RNFL thickness after removal at 51 µm, followed by nasal 65 µm, superior 255  $85 \,\mu$ m, and inferior 94  $\mu$ m. The temporal and inferior quadrants increased before and after 256 removal, at 26% and 21%, respectively.45 Another study found that RNFL thickness in-257 creased in all quadrants after SO removal compared to pre-removal. In the area of inferior 258 and superior, RNFL thickness decreased after 2 years of SO removal.<sup>46</sup> Lee et al. (2012) 259 described RNFL thickness in RRD patients with retinal detachment. At 6,12, and 24 260 months after endotamponade, values were 113.9±13.5 µm, 108.8±15.1 µm, and 104.5±14.2 261  $\mu$ m. The results showed decreased value during the follow-up period, but there were no 262 post-removal measurements. SO tamponade can affect retinal structure, and several hy-263 potheses have been proposed.<sup>24</sup> Takkar et al (2018) stated that potassium accumulation 264 and nerve degeneration cause retinal thinning, while Sebastian et al (2003) stated that it 265 may caused by mechanical stress. SO toxicity and dehydration are also hypothesized as 266 potential retinal thinning mechanisms.36,45 267

Raczynska et al. (2018) reported the effects of silicone oil on ganglion cell complex 268 (GCC) and compare it to other endotamponades like sulfur hexafluoride gas (SF6) and 269 perfluoropropane gas (C3F8). Spectral domain (SD) OCT showed a significant reduction 270 in average GCC thickness in practically all sectors in the silicone oil endotamponade 271 group at all follow-up visits, despite no visual complaints or scotomas. After surgery, 272 macula status did not change the mean of GCC.<sup>47</sup> 273

Silicone oil intraocular tamponades are safe and widely used. Several studies recommended carefully monitor SD-OCT patients with silicone oil tamponade to identify early changes in inner retinal layer thickness.<sup>48,49</sup> During SO application and its removal, BCVA correlated with central macular thickness and RNFL thickness. In RRD patients with preremoval, BCVA  $\leq 1$  and  $\geq 1$  LogMAR, temporal RNFL thickness was 110.87 µm and 96.25 µm respectively. The value dropped to 99.23 µm for  $\leq 1$  LogMAR and 87.25 µm for  $\geq 1$  279 LogMAR in 8 weeks after SO removal.

Temporal RNFL thickness changes correspond to the macula, this means that the 281 most active sites are more susceptible to retinal detachment injury and microenvironmen-282 tal changes. The foveola relies on choroidal blood vessels for oxygen and nutrition. Mac-283 ular detachment and antegrade neuronal degeneration can affect the second and third 284 neurons in the relay.<sup>45</sup> Rabina et al (2020) reported a transient reduction in central macular 285 thickness. SO thins the retinal component without affecting BCVA. Because the mechani-286 cal effect only affects the inner retinal layer and does not permanently damage the photo-287 receptors, visual acuity is minimally affected.<sup>40</sup> Doslak (1988) stated the electroretinogram 288 (ERG) declined rapidly in silicone oil filled eye, the ERG (with a functional retina) was 289 severely reduced to 15% of normal, and even with the most extreme variations of the other 290 parameters there was still a reduction (60%) of the ERG.<sup>50</sup> Christou et al. (2022) reported 291 the amplitudes of the a- and b-waves were significantly higher after SO removal than 292 those before SO removal, which means the photoreceptors should have recovered after 293 silicone oil was removed.51 294

295

# 296

#### 5. Conclusions

There were statistically significant decrease in retinal nerve fiber layer thickness and 297 central macular thickness in postoperative rhegmatogenous retinal detachment patients 298 after silicone oil removal, particularly in the inferior and superior quadrants. This result 299 may correlated with the improvement of best corrected visual acuity. 300

301

302

307

313

#### Supplementary Materials: None

Author Contributions: Conception and design: FAC, AMI; Provision of study materials or patients:303AMI, HSM, BD; Collection and assembly of data: FAC, BD; Data analysis and interpretation: JH,304ICI; Administrative support: ICI; Manuscript writing: All authors; Final approval of manuscript: All305authors.306

#### Funding: None

Institutional Review Board Statement: This study was carried out in accordance to the declaration308of Helsinki 1964, that obtained from the Biomedical Research Ethics Commission, Faculty of Medi-309cine, Hasanuddin University with approval number: 280/UN4.6.4.5.31/ PP36/2021.310

Informed Consent Statement: Informed consent was obtained from all subjects involved in the311study, including consent to publish this paper.312

**Data Availability Statement:** The data presented in this study are available on request from the 314 corresponding author. 315

Acknowledgments: All authors acknowledge all staff of Hasanuddin University Hospital, Oph-316thalmology Department and JEC Orbita for their administrative and technical support during this317study.318

Conflicts of Interest: The authors declare no conflict of interest.

Refe	rences	320
1.	Nemet A, Moshiri A, Yiu G, Loewenstein A, Moisseiev E. A Review of Innovations in Rhegmatogenous Retinal Detachment	321
	Surgical Techniques. J Ophthalmol. 2017;2017. doi:10.1155/2017/4310643	322
2.	Kuhn F, Aylward B. Rhegmatogenous retinal detachment: A reappraisal of its pathophysiology and treatment. Ophthalmic	323
	Res. 2013;51(1):15-31. doi:10.1159/000355077	324
3.	Elzarrug H, Miller KM, Fei Y, Daifalla AEM. Risk Factors for Postoperative Retinal Detachment Following Cataract Surgery.	325
	Open J Ophthalmol. 2019;09(03):141-150. doi:10.4236/ojoph.2019.93015	326
4.	Van Leeuwen R, Haarman AEG, Van De Put MAJ, Klaver CCW, Los LI. Association of Rhegmatogenous Retinal Detachment	327
	Incidence with Myopia Prevalence in the Netherlands. JAMA Ophthalmol. 2021;139(1):85-92.	328
	doi:10.1001/jamaophthalmol.2020.5114	329
5.	Nagaraj K. Pneumoretinopexy In Unusual Situations: Our Experience. Delhi J Ophthalmol. 2021;31(3). doi:10.7869/djo.622	330
6.	Chan CK, Lin SG, Nuthi ASD, Salib DM. Pneumatic Retinopexy for the Repair of Retinal Detachments: A Comprehensive	331
	Review (1986-2007). Surv Ophthalmol. 2008;53(5):443-478. doi:10.1016/j.survophthal.2008.06.008	332
7.	Reddy JC, Balasopoulou A, Kokkinos P, et al. A new normal with cataract surgery during COVID-19 pandemic. BMC	333
	<i>Ophthalmol</i> . 2017;17(1):1. doi:10.4103/ijo.IJO	334
8.	Wang A, Snead MP. Scleral buckling—a brief historical overview and current indications. Graefe's Arch Clin Exp Ophthalmol.	335
	2020;258(3):467-478. doi:10.1007/s00417-019-04562-1	336
9.	Fallico M, Alosi P, Reibaldi M, et al. Scleral Buckling: A Review of Clinical Aspects and Current Concepts. J Clin Med.	337
	2022;11(2). doi:10.3390/jcm11020314	338
10.	Watanabe A, Ishida M, Takeyama A, Ichikawa Y, Mizushima A, Imamura Y. Surgical Success Rate of Scleral Buckling	339
	Surgery and Postoperative Incidence of Cystoid Macular Edema: 10 Years of Experience at a Single Academic Hospital. J Clin	340
	<i>Med</i> . 2022;11(18). doi:10.3390/jcm11185321	341
11.	Sultan ZN, Agorogiannis EI, Iannetta D, Steel D, Sandinha T. Rhegmatogenous retinal detachment: A review of current	342
	practice in diagnosis and management. BMJ Open Ophthalmol. 2020;5(1):1-10. doi:10.1136/bmjophth-2020-000474	343
12.	Brady C, Kaiser R. Pars Plana Vitrectomy for Rhegmatogenous Retinal Detachment. Expert Tech Ophthalmic Surg.	344
	2015;2(1):239-239. doi:10.5005/jp/books/12541_27	345
13.	Vaziri K, Schwartz SG, Kishor KS, Flynn HW. Tamponade in the surgical management of retinal detachment. Clin Ophthalmol.	346
	2016;10:471-476. doi:10.2147/OPTH.S98529	347
14.	Casini G, Loiudice P, De Cillà S, Radice P, Nardi M. Sulfur hexafluoride (SF6) versus perfluoropropane (C3F8) tamponade	348
	and short term face-down position for macular hole repair: A randomized prospective study. Int J Retin Vitr. 2016;2(1):1-6.	349
	doi:10.1186/s40942-016-0036-9	350
15.	Modi A, Giridhar A, Gopalakrishnan M. Sulfurhexafluoride (SF6) versus perfluoropropane (C3F8) gas as tamponade in	351
	macular hole surgery. Retina. 2017;37(2):283-290. doi:10.1097/IAE.000000000001124	352
16.	Sebag J. Vitreous in Health and Disease. Springer Science+Business Media; 2014. doi:10.1007/978-1-4939-1086-1_10	353
17.	Schachat, Wilkinson, Charles P., Hinton, David R., Sadda, SriniVas R., Wiedemann, Peter AP. Ryan's Retina. 6th ed. Elsevier;	354
	2018. https://www.clinicalkey.com.au/dura/browse/bookChapter/3-s2.0-C20141013440	355
18.	Aziz T, Fan H, Khan FU, Haroon M, Cheng L. Modified silicone oil types, mechanical properties and applications. Polym Bull.	356
	2019;76(4):2129-2145. doi:10.1007/s00289-018-2471-2	357
19.	Barca F, Caporossi T, Rizzo S. Silicone oil: Different physical proprieties and clinical applications. Biomed Res Int. 2014;2014.	358
	doi:10.1155/2014/502143	359

20. Knorr HL, Seltsam A, Holbach L, Naumann GO. [Intraocular silicone oil tamponade. A clinico-pathologic study of 36 enucleated eyes]. *Ophthalmologe*. 1996;93(2):130-138. http://www.ncbi.nlm.nih.gov/pubmed/8652977 361

- Biswas J, Verma A, Davda MD, Ahuja S, Pushparaj V. Intraocular tissue migration of silicone oil after silicone oil tamponade: 362 A histopathological study of enucleated silicone oil-filled eyes. *Indian J Ophthalmol.* 2008;56(5):425-428. doi:10.4103/0301- 363 4738.42425 364
- Wickham L, Asaria RH, Alexander R, Luthert P, Charteris DG. Immunopathology of intraocular silicone oil: Enucleated eyes. 365 Br J Ophthalmol. 2007;91(2):253-257. doi:10.1136/bjo.2006.103564
   366
- Papp A, Kiss EB, Tímár Ö, et al. Long-term exposure of the rabbit eye to silicone oil causes optic nerve atrophy. *Brain Res* 367 *Bull*. 2007;74(1-3):130-133. doi:10.1016/j.brainresbull.2007.06.002 368
- Lee YH, Lee JE, Shin Y II, Lee KM, Jo YJ, Kim JY. Longitudinal changes in retinal nerve fiber layer thickness after vitrectomy
  for rhegmatogenous retinal detachment. *Investig Ophthalmol Vis Sci.* 2012;53(9):5471-5474. doi:10.1167/iovs.12-9782
  370
- Ichsan AM, Tajuddin AS, Muhiddin HS, Budu, Umar BT, Waspodo N. Visual acuity and contrast sensitivity outcomes based on photoreceptor layer after retinal reattachment surgery. *Edorium J Ophthalmol*. 2019;3(2):1-8. doi:10.5348/100002o02ai2019oa 372
- Soheilian M, Mazareei M, Mohammadpour M, Rahmani B. Comparison of silicon oil removal with various viscosities after 373 complex retinal detachment surgery. *BMC Ophthalmol.* 2006;6:1-6. doi:10.1186/1471-2415-6-21 374
- Kartasasmita A, Kusdiono W, Virgana R, Boesorie S. Emulsification Analysis of 1000 cs and 5000 cs Silicone Oil after 375
  Rhegmatogenous Retinal Detachment Vitrectomy Surgery. Open J Ophthalmol. 2017;07(04):231-239. 376
  doi:10.4236/ojoph.2017.74031
- Scott IU, Flynn HW, Murray TG, Smiddy WE, Davis JL, Feuer WJ. Outcomes of complex retinal detachment repair using 1000- vs 5000-centistoke silicone oil. *Arch Ophthalmol.* 2005;123(4):473-478. doi:10.1001/archopht.123.4.473
   379
- Bolukbasi S. The Effect of Silicone Oil Endotamponade on Subfoveal Choroidal Thickness After Pars Plana Vitrectomy for
  Rhegmatogenous Retinal Detachment. *Beyoglu Eye J.* 2019;4(2):97-101. doi:10.14744/bej.2019.25338
  381
- 30. Nassar GA, Youssef MM, Hassan LM, Makled HS. Retinal Sensitivity before and after Silicone Oil Removal Using
  382 Microperimetry. J Ophthalmol. 2019;2019. doi:10.1155/2019/2723491
  383
- Abu Al-Naga ABFAA-N, Khalil HF, Mostafa MM, Gomaa BIK. Macular Microstructure Assessment by Optical Coherence 384 Tomography and Fundus Fluorescein Angiography before and after Silicone Oil Removal. *Egypt J Hosp Med*. 2019;75(6):3083-385 3092. doi:10.21608/ejhm.2019.34242
- Brănişteanu DC, Moraru A, Bîlha A. Anatomical results and complications after silicone oil removal. *Rom J Ophthalmol.* 387 2017;61(4):261-266. doi:10.22336/rjo.2017.47
  388
- 33. Saleh OA, Fleissig E, Barr CC. Outcomes After the Use of Silicone Oil in Complex Retinal Detachment Repair. J Vitreoretin 389 Dis. 2020;4(2):96-102. doi:10.1177/2474126419896658 390
- Issa R, Xia T, Zarbin MA, Bhagat N. Silicone oil removal: post-operative complications. *Eye*. 2020;34(3):537-543.
  doi:10.1038/s41433-019-0551-7
  392
- Jawad M, Khan B, Shah MA, Qayum I, Aftab M. Changes Of Intraocular Pressure In Vitrectomised Eyes After Removal Of Silicone Oil. J Ayub Med Coll Abbottabad. 2016;28(2):327-330.
   394
- Wolf S, Schön V, Meier P, Wiedemann P. Silicone oil-RMN3 mixture ('heavy silicone oil') as internal tamponade for 395 complicated retinal detachment. *Retina*. 2003;23(3):335-342. doi:10.1097/00006982-200306000-00008
  396
- 37. Er D, Öner H, Kaya M, Dönmez O. Evaluation of the effects of silicone oil on the macula with optical coherence tomography 397 with retinal detachment. Turkish Ophthalmol. 2021;51(4):218-224. patients rhegmatogenous I 398 in doi:10.4274/tjo.galenos.2020.48376 399
- Faisal SM, Tahir MA, Achakzai NU, Abbasi S, Aziz-Ur-rehman. Effect of Silicon Oil Tamponade and Its Removal on Central
  Macular Thickness in Cases of Rhegmatogenous Retinal Detachment Using Swept Source OCT. *Pakistan J Ophthalmol.* 2022;38(4):234-238. doi:10.36351/pjo.v38i4.1437
- 39. Bae K, Lee SM, Kang SW, Kim ES, Yu SY, Kim KT. Atypical epiretinal tissue in full-thickness macular holes: Pathogenic and 403

	prognostic significance. Br J Ophthalmol. 2019;103(2):251-256. doi:10.1136/bjophthalmol-2017-311810	404
40.	Rabina G, Azem N, Barequet D, Barak A, Loewenstein A, Schwartz S. Silicone Oil Tamponade Effect on Macular Layer	405
	Thickness and Visual Acuity. Retina. 2020;40(5):998-1004. doi:10.1097/IAE.00000000002464	406
41.	Rabina G. FULL-THICKNESS MACULAR HOLE IN AGE-RELATED MACULAR DEGENERATION PATIENTS WITH	407
	TWO DISTINCT ENTITIES. J Retin Vitr Dis ?. 2021;41(10):2066-2072.	408
42.	Kheir WJ, Mehanna C-J, Koaik M, Bashshur Z. Macular Changes on Optical Coherence Tomography Before, During, and	409
	After Silicone Oil Tamponade for Macula-On Retinal Detachment: A Case Series. J Vitreoretin Dis. 2018;2(5):297-301.	410
	doi:10.1177/2474126418785538	411
43.	Caramoy A, Foerster J, Allakhiarova E, et al. Spectral-domain optical coherence tomography in subjects over 60 years of age,	412
	and its implications for designing clinical trials. Br J Ophthalmol. 2012;96(10):1325-1330. doi:10.1136/bjophthalmol-2012-301885	413
44.	Klettner A, Harms A, Waetzig V, Tode J, Purtskhvanidze K, Roider J. Emulsified silicone oil is taken up by and induces pro-	414
	inflammatory response in primary retinal microglia. Graefes Arch Clin Exp Ophthalmol. 2020;258(9):1965-1974.	415
	doi:10.1007/s00417-020-04763-z	416
45.	Takkar B, Azad R, Kamble N, Azad S. Retinal nerve fiber layer changes following primary retinal detachment repair with	417
	silicone oil tamponade and subsequent oil removal. J Ophthalmic Vis Res. 2018;13(2):124-129. doi:10.4103/jovr.jovr_134_16	418
46.	Mirza E. Evaluation of The Effect of Intraocular Silicone Oil on Retinal Nerve Fiber Layer Thickness in Patients Treated with	419
	Pars Plana Vitrectomy and Endolaser for Rhegmatogenous Retinal Detachment. Retin Vitr. 2018;27(September):231-238.	420
47.	Raczyńska D, Mitrosz K, Raczyńska K, Glasner L. The Influence of Silicone Oil on the Ganglion Cell Complex After Pars	421
	Plana Vitrectomy for Rhegmatogenous Retinal Detachment. Curr Pharm Des. 2018;24(29):3476-3493.	422
	doi:10.2174/1381612824666180813115438	423
48.	Morescalchi F, Costagliola C, Duse S, et al. Heavy silicone oil and intraocular inflammation. Biomed Res Int. 2014;2014.	424
	doi:10.1155/2014/574825	425
49.	Pichi F, Hay S, Abboud EB. Inner retinal toxicity due to silicone oil: a case series and review of the literature. Int Ophthalmol.	426
	2020;40(9):2413-2422. doi:10.1007/s10792-020-01418-0	427
50.	Doslak MJ. A Theoretical study of the effect of silicone oil on the electroretinogram. Investig Ophthalmol Vis Sci.	428
	1988;29(12):1881-1884.	429
51.	Christou EE, Zafeiropoulos P, Bagli E, Katsanos A, Asproudis I, Stefaniotou M. Electroretinogram changes before and after	430
	silicone oil removal in eyes with macula-off rhegmatogenous retinal detachment. 2022;3(December):119-127.	431
		432 433



Article



1

2

3

4

5

6

30

31

# RETINAL NERVE FIBER LAYER CHANGES AFTER INTRA-OCULAR SILICONE OIL TAMPONADE IN RHEGMATOG-ENOUS RETINAL DETACHMENT

# Fitri Annur Chikmah<sup>1,2</sup>, Andi Muhammad Ichsan<sup>1,2,3\*</sup>, Itzar Chaidir Islam<sup>1</sup>, Joko Hendarto<sup>2,4</sup>, Habibah Setyawati Muhiddin<sup>1,2,3</sup>, Budu<sup>1,2,3</sup>

<sup>1</sup>Ophthalmology Department, Faculty of Medicine, Hasanuddin University, Makassar, Indonesia <sup>2</sup>Hasanuddin University Hospital, Makassar, Indonesia <sup>3</sup>JEC Orbita, Makassar, Indonesia

<sup>4</sup> Public Health Medicine Department, Faculty of Medicine, Hasanuddin University, Makassar, Indonesia \*Correspondence: am\_ichsan@med.unhas.ac.id; Tel.: +6281342280880

Abstract: Rhegmatogenous retinal detachment (RRD) is a serious and emergency condition that 12 may cause visual disturbance. Treatment include pars plana vitrectomy with tamponade such as 13 intraocular gas or silicone oil (SO). In many countries, silicone oil is still favorable compared to 14intraocular gases as intraocular tamponade for reattachment of retinal detachment surgery. The ap-15 plication provides a higher anatomical success rate, especially in cases of proliferative vitreoreti-16 nopathy (PVR) that were previously considered untreatable. Objective assessment of the retinal 17 nerve fiber layer (RNFL) using optical coherence tomography (OCT) in the eye with silicone oil 18 tamponade is a challenge because of the limitations and difficulties in taking images. This study 19 aims to assess RNFL thickness changes in rhegmatogenous retinal detachment patients using SO 20 tamponade and subsequent its removal that conducted on a total of 35 postoperative RRD patients. 21 Central macular and RNFL thickness, as well as best-corrected visual acuity (BCVA) were recorded 22 at the time of tamponade and after removal of SO on 1 week, 4, and 8 weeks respectively. The results 23 showed that the changes in RNFL thickness were significantly decreased in the group of ≤6 month, 24 especially in the superior and inferior quadrants, and BCVA increased after SO removal (p<0.05). 25 Central macular thickness was significant (p=0.02) at the end of the visit. Improved visual acuity is 26 associated with decreased of RNFL and central macular thickness after SO removal. 27

Keywords:Silicone oil tamponade, rhegmatogenous retinal detachment, retinal nerve fiber layer,28central macular thickness.29

**Citation:** To be added by editorial staff during production.

Received: date Accepted: date Published: date

**Publisher's Note:** MDPI stays neutral with regard to jurisdictional claims in published maps and institutional affiliations.



**Copyright:** © 2022 by the authors. Submitted for possible open access publication under the terms and conditions of the Creative Commons Attribution (CC BY) license (https://creativecommons.org/license s/by/4.0/).

#### 1. Introduction

Rhegmatogenous retinal detachment (RRD) is the separation of neurosensory layer 32 retina from the retinal pigmen epithelium (RPE) with full thickness break in the retina. In 33 most cases, these breaks are brought about by vitreous traction on the retina, which also 34 makes it possible for fluid to accumulate in the subretinal region.<sup>1</sup> This pathologic condi-35 tion is devastating and need for immediate treatment as it may result vision loss. The 36 number of cases with a prevalence of 1 in 10,000 cases per year.<sup>2</sup> Age, gender, history of 37 cataract surgery, and myopic status are all variables that might increase the likelihood of 38 developing rhegmatogenous retinal detachment. There is an increased risk of RRD in my-39 opic patients by a factor of ten for every three dioptres. In Asia, the rate of high myopia 40 among school-aged children is as high as 80%.<sup>3</sup> The risk of RRD varies not just by myopic 41 status but also male gender and race Caucasian and Asians having a relatively higher risk 42 than other groups.<sup>4</sup> 43

44

45

The treatment of RRD including surgery of pneumatic retinopexy (PnR), scleral 46 buckling (SB), and pars plana vitrectomy (PPV). Pneumatic retinopexy is a non-incisional, 47 minimally invasive surgical surgery that was initially reported by Rosengren in 1938.<sup>5</sup> It 48 is used to cure rhegmatogenous retinal detachment with the location of superior breaks. 49 In PnR, the fundamental surgical processes include retinopexy of retinal break by using 50 cryotherapy or laser photocoagulation, intraocular gas injection either before or after ret-51 inopexy, and the maintenance of an appropriate head position for the required amount of 52 time following surgery.6,7 53

Scleral buckling is a surgical procedure that repairs retinal breaks and reduces vitre-54 ous stress on retinal tears. Since the 1950s, SB has been used as either the primary or sec-55 ondary treatment for RRD repair. This approach was inspired by Jules Gonin's 8, and until 56 now SB is still the choice of option the treatment for phakic eyes with localized RRD ac-57 companied with small anterior holes or retinal dialysis, especially when the sign of pro-58 liferative vitreoretinopathy (PVR) is not present. The buckle creates a depression in the 59 sclera, to reattach the retinal separation of the neurosensory retinal (NSR) layer to the ret-60 inal pigmen epithelium (RPE). The surgery is based on two key principles: the closing of 61 retinal tears and the creation of a lasting chorioretinal adhesion.<sup>9</sup> Both of these principles 62 are essential to the success of the operation. It has been shown that scleral buckling pro-63 vides better morphological and functional results in phakic eyes when compared to vitrec-64 tomy, when the separation is simple or relatively less complicated.<sup>10,11</sup> 65

In some circumstances, RRD are associated with vitreous opacities that obscure the 66 retinal view, giant retinal breaks, posterior retinal breaks that cannot be easily reached by 67 buckling or any related condition with vitreoretinal traction that cannot be relieved by 68 SB.12 In cases of retinal detachment requiring PPV, tamponade agents such as intraocular 69 gases or silicone oils (SO) are used to restore intraocular volume and apply surface tension 70 to the entire detached retinal surface.<sup>13</sup> In contrast to PnR, which makes use of intraocular 71 gases that are not diluted and expand, tamponade in PPV is typically achieved by com-72 pletely filling the vitreous cavity with non-expanding gases that have been diluted in air 73 at isovolumetric concentrations (for example, 20% SF6 or 14% C3F8). This is done in order 74 to prevent the vitreous cavity from being displaced. 14,15 75

The application of SO provides a higher anatomical success rate, especially in cases 76 of PVR that were previously considered untreatable.<sup>16,17</sup> SO must displace retinal aqueous 77 humor to work as an internal tamponade. This function depends on four physical param-78 eters, including specific gravitation, buoyancy, interfacial tension, and viscosity.<sup>18</sup> Silicone 79 oil floats in vitreous cavity because the specific gravity is 0.97, its bubbles' surface tension 80 may change after injection into the eye. Higher viscosity silicone oils may emulsify less. 81 In the vitreous cavity, buoyancy and gravity operate on an intraocular tamponade agent 82 that presses against the retina as downward force. Moreover, the interfacial tension is the 83 interaction between two immiscible chemicals, such silicone oil and aqueous humor. Cur-84 rent silicone oils have viscosities ranging from one thousand (MW 37 kDa) to five thou-85 sand cSt (MW 65 kDa).18,19 86

A study of SO tamponade in rabbit eyes showed a significant reduction in myelinated optic nerve fibers. Human and animal studies report silicone oil migration to ocular tissues, including the optic nerve, and macrophage-mediated inflammatory responses. The objective assessment of retinal nerve fiber layer (RNFL) in the eyes with intraocular SO tamponade is difficult due to imaging limitations. Optical coherence tomography 91 (OCT) is a non-contact and non-invasive technology used to describe and monitor retinal
 layers and optic nerve morphology. It can detect retinal nerve tissue loss by quantitatively
 measuring RNFL thickness at high resolution.<sup>20–23</sup> Meanwhile, recent advances in vitre oretinal surgery have improved surgical outcomes.<sup>24</sup> Various factors including the height
 of the macular detachment and outer retinal subfoveal changes, have been evaluated for
 visual acuity outcomes in RRD.<sup>25</sup>

This study aims to assess the retinal nerve fiber layer thickness changes, intraocular98pressure and central macular thickness, and their correlation with best corrected visual99acuity outcome in rhegmatogenous retinal detachment patients using silicone oil tamponade and subsequent its removal.100

102

103

### 2. Materials and Methods

This study was a prospective cohort study that conducted at Hasanuddin University Hospital and JEC-ORBITA eye clinic, Makassar, Indonesia, to evaluate the changes in retinal nerve fiber layer thickness and central macular thickness in patients of rhegmatogenous retinal detachment using intraocular tamponade silicone oil and after its removal. 107

A total of 35 patients fulfilled the inclusion criterias and underwent pars plana vitrec-108 tomy followed by silicone oil as intraocular tamponade. The range of patient age was 15 109 - 60 years old as well as willing to participate in the study and signed the informed con-110 sent. Meanwhile, the exclusion criterias were the presence of macular abnormalities such 111 as epiretinal membrane (ERM), macular hole, and all cases requiring internal limiting 112 membrane (ILM) or ERM peeling, glaucomatous optic neuropathy, and non-cooperative 113 patients. Others with a history of ocular trauma and retinal vascular disease were also 114 excluded. Patients are declared dropouts when they did not follow up according to the 115 time schedule and experienced retinal redetachment after the removal of silicone oil. 116

The silicone oils used were SO 1300 and 5000 cSt with the duration of intraocular 117 tamponade ranging from 3 to 12 months. Silicone oil removal was performed when com-118 plete retinal attachment status was achieved or there were any signs of silicone oil emul-119 sification. All patients who fulfilled the inclusion criterias were examined for visual acu-120 ity, anterior segment of the eye, intraocular pressure, indirect funduscopy, and OCT (Hei-121 delberg engineering, HRA OCT Spectralis®) for the examination of RNFL and CMT using 122 three circular scans with a diameter of 3.4 mm for each eye, as well as macula. This exam-123 ination was carried out serially before removal (group 1) and after SO removal in 1 week 124 (group 2), 4 weeks (group 3), and 8 weeks (group 4). All results were recorded and ana-125 lyzed using paired t-test and repeated ANOVA followed by post-hoc Bonferroni test, sig. 126 p<0.05. 127

128

#### 3. Results

The mean difference in retinal nerve fiber layer thickness, central macular thickness, 130 intraocular pressure, and best corrected visual acuity before and after SO removal is shown in table 1. In figure 1, the data was divided based on intraocular tamponade SO duration ( $\leq 6$  months and >6 months). Statistical analysis found that there were significant difference between RNFL thickness  $\leq 6$  months in the areas of superior (p<0.001) and temporal (p<0.001), CMT  $\leq 6$  months (p<0.001), and BCVA measurements  $\leq 6$  and >6 months (p<0.001). Therefore, a post-hoc analysis was performed on RNFL thickness, CMT, and 136

BCVA based on the duration of silicone oil was displayed in table 2. Moreover, the correlation of significant value of RNFL (superior and temporal) thickness and CMT with137BCVA was shown in figure 2.139

Variables	Pre SO removal	1 wk	4 wk	8 wk	p-value	
	Fre 50 removal	Post SO removal	Post SO removal	Post SO removal		
RNFL (µm)						
Inferior	$154,31 \pm 44,05$	$142,23 \pm 38,46$	138,34 ± 35,66	$139,69 \pm 36,38$	0,17	
Superior	139,31 ± 34,71	$142,86 \pm 42,86$	128,91 ± 27,16	121,94 ± 25,47	<0,001*	
Nasal	98,97 ± 34,50	$91,37 \pm 28,54$	89,77 ± 32,79	90,40 ± 31,43	0,34	
Temporal	$109,20 \pm 44,92$	$109,43 \pm 42,85$	102,11 ± 31,79	97,86 ± 31,23	0,02*	
CMT (µm)	$265,91 \pm 20,01$	269,46 ± 18,52	$263,14 \pm 22,14$	257,14 ± 22,17	<0,001*	
IOP (mmHg)	$14,94 \pm 2,74$	$14,46 \pm 2,72$	$14,06 \pm 2,51$	$14,06 \pm 2,87$	0,08	
BCVA (LogMAR)	$0,75 \pm 0,33$	$0,69 \pm 0,29$	$0,61 \pm 0,29$	$0,58 \pm 0,27$	<0,001*	

Table 1. The mean difference in best corrected visual acuity, intraocular pressure, central macular thickness, and retinal nerve	141
fiber layer thickness between pre and post silicone oil removal.	142

Description: IOP: Intraocular pressure; BCVA: Best corrected visual acuity; \*sig., p<0.05

SO: Silicone oil; OCT: Optical coherence tomography, LogMAR: Logarithm of the minimum angle of resolution; RNFL: Retinal nerve 144 fiber layer; CMT: Central macular thickness. 145

Based on the table 1, it can be seen that RNFL thickness were significantly decreased at 4 and 8 weeks after SO removal (p<0.05). Similar result was found in CMT that the thickness of central macular was significantly decreased post SO removal (p<0.001). The IOP did not show any significant difference between pre- and post SO removal (p>0.05). 149 Meanwhile, BCVA showed increased value after SO removal (p<0.001). 150

151

143



Figure 1. Average value of (A) RNFL thickness, (B) CMT, (C) IOP, and (D) BCVA based on duration of use SO on measurement 153 time of pre and post silicone oil removal in rhegmatogenous retinal detachment patients. 154

Table 2. Post-Hoc analysis on best corrected visual acuity, central macular thickness, retinal nerve fiber layer thickness based on155the duration of silicone oil, and central macular thickness on best corrected visual acuity in rhegmatogenous retinal detachment156patients157

¥7			Mary Difference		95%	6 CI
Variables	Gro	oup	Mean Difference	p-value	Lower	Upper
		2	0,04	0,57	-0,03	0,12
	1	3	0,11	<0,001*	0,04	0,19
BCVA		4	0,14	<0,001*	0,06	0,23
≤6 mos group	2	3	0,07	0,04	0,00	0,14
	Z	4	0,10	<0,001*	0,02	0,17
	3	4	0,02	0,37	-0,01	0,07
		2	0,10	0,90	-0,13	0,34
	1	3	0,19	0,01*	0,04	0,35
BCVA		4	0,25	0,07	-0,02	0,52
>6 mos group	2	3	0,09	0,39	-0,06	0,25
	2	4	0,14	0,08	-0,01	0,31
	3	4	0,05	1,00	-0,11	0,21
		2	-2,17	1,00	-14,63	10,27
	1	3	4,57	1,00	-9,25	18,39
CMT		4	9,03	0,43	-4,70	22,77
>6 mos group	2	3	6,75	0,15	-1,40	14,90
	2	4	11,21	0,04*	0,26	22,16
	3	4	4,46	0,57	-2,91	11,84
		2	8,25	0,06	-0,53	17,03
	1	3	15,57	0,04*	0,76	30,38
RNFL Superior		4	14,85	0,02*	2,00	27,70
<6 mos group	2	3	7,32	0,16	-3,13	17,78
	2	4	6,60	0,19	-3,50	16,72
	3	4	-0,71	0,87	-9,56	8,13
		2	-4,42	1,00	-13,53	4,67
	1	3	7,00	1,00	-7,54	2154
RNFL Temporal		4	13,17	0,05*	-0,30	26,65
<6 mos group		3	11,42	0,19	-2,96	25,82
	2	4	17,60	0,01*	3,06	31,15
	3	4	6,17	0,03*	0,25	12,10

Group 1: Pre-SO removal; Group 2: 1 week post SO removal; Group 3: 4 weeks post SO removal; Group 4: 8 weeks post SO removal. Post-hoc test (Bonferroni), \*sig., p<0.05.

Table 2 shows post-hoc analysis of best corrective visual acuity, central macular thickness, and retinal nerve fiber layer162thickness, there are significant difference among groups with group 4 (8 weeks post SO removal) was the most significant163improvement in all variables (p<0.05).</td>164

159 160





167

Figure 2. (A)Temporal RNFL thickness, (B) Superior RNFL thickness and (C) Central Macular thickness to BCVA in rhegmatog-<br/>enous retinal detachment patients pre- and post SO removal.168169

Figure 2 shows the relationship between retinal nerve fiber layer thickness and CMT with BCVA. In Figures 2A and 2B it can170be seen that there is a decrease in the thickness of the retinal nerve fiber layer both on the superior and temporal sides before and171after SO removal. Similar results were also shown by the comparison of CMT and BCVA (2C) that macular thickness decreased with172the duration of follow-up.173

174

165 166

#### 4. Discussion

In this study, the viscosity of silicone oil that mostly used were SO 1,300 cSt for the primary reattachment surgery and 5,000 cSt for the redetachment patients. It is similar with a study by Soheilian et al (2006) reported that the use of SO 5,000 cSt was associated with a high incidence of retinal redetachment after SO removal.<sup>26</sup> A study by Kartasasmita et al. (2017) found that SO 1,000 emulsified more than SO 5,000.<sup>27</sup> A retrospective study by Scott et al (2006) on 325 eyes with complex retinal detachment with anatomic success rates and visual acuity had no significant difference between SO 1,300 and 5,000 cSt.<sup>28</sup>

In this study, the mean BCVA before silicone oil removal was 0.75 LogMAR, but 184 afterward it improved to 0.69, 0.61, and 0.58 at 1, 4, and 8 weeks post SO removal respec-185 tively. Similar results were found by Selim et al. (2019), who assessed BCVA before and 8 186 weeks after removal, the BCVA was 0.05 dec and 0.05-0.8 dec, consecutively.<sup>29</sup> A study by 187 Nassar et al. (2019) also reported that 6 months or >6 months of SO application affected 188 BCVA. Increased of IOP may damage the fovea through mechanical stress, and can caused 189 loss of outer nuclear layer cell bodies. Increased IOP may mechanically stress the fovea, 190 causing outer nuclear layer cell body loss. Thus, this drop in IOP may have improved 191 retinal sensitivity. In a recent macula-on retinal detachment research, higher IOP during 192 SO endotamponade was the biggest risk factor for vision loss.<sup>30</sup> Abu Al Naga et al. (2019) 193 and Ghada et al (2019) reported BCVA improves 4 weeks after removal by 1.06-2.1 folds 194 higher (p<0.05) and the mean IOP before and after 4 weeks of removal were 20.18 mmHg 195 and 14.18 mmHg (p=0.025).31 196

Our study found that IOP was not Similar result was reported by Nassar et al (2019), 197 Increased of IOP may damage the fovea through mechanical stress, and can caused loss 198 of outer nuclear layer cell bodies. Increased IOP may mechanically stress the fovea, caus-199 ing outer nuclear layer cell body loss. Thus, this drop in IOP may have improved retinal 200 sensitivity. In a recent macula-on retinal detachment research, higher IOP during SO en-201 dotamponade was the biggest risk factor for vision loss significantly different at pre- and 202 post SO removal (p=0.08). This result is similar to the study by Brănișteanu et al (2017) 203 that report of a decrease in IOP post SO removal.<sup>32</sup> 204

Saleh et al (2020) reported a different result which IOP was significantly increased 205 from the baseline value when using endotamponade, from 15±5 mmHg to 20±11 mmHg 206 (p<0.001). However, after removal, it significantly reduced to 15±6 mmHg at the last visit 207 with p<0.001.<sup>33</sup> Several reports also showed that the first sign of SO emulsification can be 208 found within the first 3 months postoperatively, or even 4 weeks after endotamponade. 209 Due to a large number of cases of SO emulsification within 1 year, the consensus recom-210 mended that removal must be carried out within this time interval.<sup>32,33</sup> The mean IOP for 211 all age groups and duration of SO application did not affect pre-removal measurements 212 or follow-up. According to Issa et al (2020), who studied post- SO removal complications, 213 IOP pre-removal was 15.7±5.1 mmHg and decreased to 15.0±5.8 mmHg at the second 214 month of follow-up. Jawad et al (2016) observed changes in IOP during SO tamponade 215 and after removal. The mean of IOP measurements in pre-SO removal was 27.35±9.20 216 mmHg, but it decreased to 16.10±14mmHg after 6 months.<sup>34-36</sup> 217

In this study, the mean of CMT was  $265.91\pm20.01 \ \mu\text{m}$ . In the first week post- SO removal, it was  $269.46\pm18.52 \ \mu\text{m}$ , then gradually decreased to  $263.14\pm22.14 \ \mu\text{m}$  and  $219 \ 257.16\pm22.17 \ \mu\text{m}$  after 4 and 8 weeks. Dugyu et al. (2021) reported that there was an increase in CMT values after 1 month SO removal. This is presumably associated with inflammation and the incidence of central macular edema (CME). The inflammatory 222 response to SO tends to continue until post SO removal. The CMT area reduces as the decreases of inflammatory response, and this will in turn improve the visual acuity.<sup>37</sup> 224

Because of the wide disparity in CMT values depending on several factors such as 226 age, gender, and ethnicity, it is possible to get more consistent findings by comparing the 227 CMT values of both eyes belonging to the same person.<sup>38</sup> Following tamponade with sili-228 cone oil, Bae et al. (2019) found that the structure of the participants' macular tissue was 229 altered in 46 patients. Epiretinal membrane (26.1% of cases), cystoid macular edema 230 (19.6% of cases), and a decrease in the thickness of the central macular area were changed 231 that occurred in the retinal structure. Once the silicone oil was removed, these alterations 232 were able to be recovered.39 233

In the most recent study conducted by Rabina et al. (2020) that reported 41 patients, 234 showed a temporary decrease in retinal thickness, particularly in the inner retinal layers. 235 However, after the silicone oil was removed from their eyes, these patients' retinas regained the thickness levels of the healthy structure.<sup>40</sup> Another study that included 10 people and their eyes found that a tamponade of silicone oil caused the fovea to become flatter. Following the removal of the silicone oil, the phenomenon reverted, and the fovea reclaimed the thickness as it had before to the operation.<sup>38</sup> 240

The thickness of the subfoveal choroidal layer and the retinal layer both reduced noticeably as a result of the SO tamponade. According to the findings of study conducted by Kheir WJ et al. (2018), CMT levels dropped when the SO tamponade was applied, but they increased when the SO was withdrawn. Nevertheless, these changes did not reach the level of statistical significance (p = 0.44).<sup>42</sup> In addition, the inner retinal layers were shown to be much thinner in the presence of SO tamponade in comparison to healthy eyes in two separate tests that were carried out by Purtskhvanidze et al. and Caramoy et al.<sup>43,44</sup> 247

During tamponade, the RNFL thickness was measured and continuously evaluated 248 until 8 weeks after SO removal. After 8 weeks of removal, the RNFL thickened in the nasal 249 quadrant from  $98,97 \pm 34,50 \ \mu m$  to  $90,40 \pm 31,43 \ \mu m$ , in the temporal area  $109,20 \pm 44,92 \ \mu m$ 250 to 97,86  $\pm$  31,23 $\mu$ m, in superior area 139,31  $\pm$  34,71  $\mu$ m to 121,94  $\pm$  25,47 $\mu$ m and in the 251 inferior area  $154,31 \pm 44,05 \ \mu m$  to  $139,69 \pm 36,38 \ \mu m$ . In this study, superior and temporal 252 nerve fiber layer thickness was significantly decreased at the 8 weeks after SO removal 253 (p<0.001). Takkar et al. (2018) reported similar results, with the temporal quadrant had the 254 lowest mean RNFL thickness after removal at 51 µm, followed by nasal 65 µm, superior 255  $85 \,\mu$ m, and inferior 94  $\mu$ m. The temporal and inferior quadrants increased before and after 256 removal, at 26% and 21%, respectively.45 Another study found that RNFL thickness in-257 creased in all quadrants after SO removal compared to pre-removal. In the area of inferior 258 and superior, RNFL thickness decreased after 2 years of SO removal.<sup>46</sup> Lee et al. (2012) 259 described RNFL thickness in RRD patients with retinal detachment. At 6,12, and 24 260 months after endotamponade, values were 113.9±13.5 µm, 108.8±15.1 µm, and 104.5±14.2 261  $\mu$ m. The results showed decreased value during the follow-up period, but there were no 262 post-removal measurements. SO tamponade can affect retinal structure, and several hy-263 potheses have been proposed.<sup>24</sup> Takkar et al (2018) stated that potassium accumulation 264 and nerve degeneration cause retinal thinning, while Sebastian et al (2003) stated that it 265 may caused by mechanical stress. SO toxicity and dehydration are also hypothesized as 266 potential retinal thinning mechanisms.36,45 267

Raczynska et al. (2018) reported the effects of silicone oil on ganglion cell complex 268 (GCC) and compare it to other endotamponades like sulfur hexafluoride gas (SF6) and 269 perfluoropropane gas (C3F8). Spectral domain (SD) OCT showed a significant reduction 270 in average GCC thickness in practically all sectors in the silicone oil endotamponade 271 group at all follow-up visits, despite no visual complaints or scotomas. After surgery, 272 macula status did not change the mean of GCC.<sup>47</sup> 273

Silicone oil intraocular tamponades are safe and widely used. Several studies recommended carefully monitor SD-OCT patients with silicone oil tamponade to identify early changes in inner retinal layer thickness.<sup>48,49</sup> During SO application and its removal, BCVA correlated with central macular thickness and RNFL thickness. In RRD patients with preremoval, BCVA  $\leq 1$  and  $\geq 1$  LogMAR, temporal RNFL thickness was 110.87 µm and 96.25 µm respectively. The value dropped to 99.23 µm for  $\leq 1$  LogMAR and 87.25 µm for  $\geq 1$  279 LogMAR in 8 weeks after SO removal.

Temporal RNFL thickness changes correspond to the macula, this means that the 281 most active sites are more susceptible to retinal detachment injury and microenvironmen-282 tal changes. The foveola relies on choroidal blood vessels for oxygen and nutrition. Mac-283 ular detachment and antegrade neuronal degeneration can affect the second and third 284 neurons in the relay.<sup>45</sup> Rabina et al (2020) reported a transient reduction in central macular 285 thickness. SO thins the retinal component without affecting BCVA. Because the mechani-286 cal effect only affects the inner retinal layer and does not permanently damage the photo-287 receptors, visual acuity is minimally affected.<sup>40</sup> Doslak (1988) stated the electroretinogram 288 (ERG) declined rapidly in silicone oil filled eye, the ERG (with a functional retina) was 289 severely reduced to 15% of normal, and even with the most extreme variations of the other 290 parameters there was still a reduction (60%) of the ERG.<sup>50</sup> Christou et al. (2022) reported 291 the amplitudes of the a- and b-waves were significantly higher after SO removal than 292 those before SO removal, which means the photoreceptors should have recovered after 293 silicone oil was removed.51 294

295

# 296

#### 5. Conclusions

There were statistically significant decrease in retinal nerve fiber layer thickness and 297 central macular thickness in postoperative rhegmatogenous retinal detachment patients 298 after silicone oil removal, particularly in the inferior and superior quadrants. This result 299 may correlated with the improvement of best corrected visual acuity. 300

301

302

307

313

#### Supplementary Materials: None

Author Contributions: Conception and design: FAC, AMI; Provision of study materials or patients:303AMI, HSM, BD; Collection and assembly of data: FAC, BD; Data analysis and interpretation: JH,304ICI; Administrative support: ICI; Manuscript writing: All authors; Final approval of manuscript: All305authors.306

#### Funding: None

Institutional Review Board Statement: This study was carried out in accordance to the declaration308of Helsinki 1964, that obtained from the Biomedical Research Ethics Commission, Faculty of Medi-309cine, Hasanuddin University with approval number: 280/UN4.6.4.5.31/ PP36/2021.310

Informed Consent Statement: Informed consent was obtained from all subjects involved in the311study, including consent to publish this paper.312

**Data Availability Statement:** The data presented in this study are available on request from the 314 corresponding author. 315

Acknowledgments: All authors acknowledge all staff of Hasanuddin University Hospital, Oph-<br/>thalmology Department and JEC Orbita for their administrative and technical support during this<br/>study.316317318

Conflicts of Interest: The authors declare no conflict of interest.

Refe	rences	320
1.	Nemet A, Moshiri A, Yiu G, Loewenstein A, Moisseiev E. A Review of Innovations in Rhegmatogenous Retinal Detachment	321
	Surgical Techniques. J Ophthalmol. 2017;2017. doi:10.1155/2017/4310643	322
2.	Kuhn F, Aylward B. Rhegmatogenous retinal detachment: A reappraisal of its pathophysiology and treatment. Ophthalmic	323
	Res. 2013;51(1):15-31. doi:10.1159/000355077	324
3.	Elzarrug H, Miller KM, Fei Y, Daifalla AEM. Risk Factors for Postoperative Retinal Detachment Following Cataract Surgery.	325
	Open J Ophthalmol. 2019;09(03):141-150. doi:10.4236/ojoph.2019.93015	326
4.	Van Leeuwen R, Haarman AEG, Van De Put MAJ, Klaver CCW, Los LI. Association of Rhegmatogenous Retinal Detachment	327
	Incidence with Myopia Prevalence in the Netherlands. JAMA Ophthalmol. 2021;139(1):85-92.	328
	doi:10.1001/jamaophthalmol.2020.5114	329
5.	Nagaraj K. Pneumoretinopexy In Unusual Situations: Our Experience. Delhi J Ophthalmol. 2021;31(3). doi:10.7869/djo.622	330
6.	Chan CK, Lin SG, Nuthi ASD, Salib DM. Pneumatic Retinopexy for the Repair of Retinal Detachments: A Comprehensive	331
	Review (1986-2007). Surv Ophthalmol. 2008;53(5):443-478. doi:10.1016/j.survophthal.2008.06.008	332
7.	Reddy JC, Balasopoulou A, Kokkinos P, et al. A new normal with cataract surgery during COVID-19 pandemic. BMC	333
	<i>Ophthalmol</i> . 2017;17(1):1. doi:10.4103/ijo.IJO	334
8.	Wang A, Snead MP. Scleral buckling—a brief historical overview and current indications. Graefe's Arch Clin Exp Ophthalmol.	335
	2020;258(3):467-478. doi:10.1007/s00417-019-04562-1	336
9.	Fallico M, Alosi P, Reibaldi M, et al. Scleral Buckling: A Review of Clinical Aspects and Current Concepts. J Clin Med.	337
	2022;11(2). doi:10.3390/jcm11020314	338
10.	Watanabe A, Ishida M, Takeyama A, Ichikawa Y, Mizushima A, Imamura Y. Surgical Success Rate of Scleral Buckling	339
	Surgery and Postoperative Incidence of Cystoid Macular Edema: 10 Years of Experience at a Single Academic Hospital. J Clin	340
	<i>Med</i> . 2022;11(18). doi:10.3390/jcm11185321	341
11.	Sultan ZN, Agorogiannis EI, Iannetta D, Steel D, Sandinha T. Rhegmatogenous retinal detachment: A review of current	342
	practice in diagnosis and management. BMJ Open Ophthalmol. 2020;5(1):1-10. doi:10.1136/bmjophth-2020-000474	343
12.	Brady C, Kaiser R. Pars Plana Vitrectomy for Rhegmatogenous Retinal Detachment. Expert Tech Ophthalmic Surg.	344
	2015;2(1):239-239. doi:10.5005/jp/books/12541_27	345
13.	Vaziri K, Schwartz SG, Kishor KS, Flynn HW. Tamponade in the surgical management of retinal detachment. Clin Ophthalmol.	346
	2016;10:471-476. doi:10.2147/OPTH.S98529	347
14.	Casini G, Loiudice P, De Cillà S, Radice P, Nardi M. Sulfur hexafluoride (SF6) versus perfluoropropane (C3F8) tamponade	348
	and short term face-down position for macular hole repair: A randomized prospective study. Int J Retin Vitr. 2016;2(1):1-6.	349
	doi:10.1186/s40942-016-0036-9	350
15.	Modi A, Giridhar A, Gopalakrishnan M. Sulfurhexafluoride (SF6) versus perfluoropropane (C3F8) gas as tamponade in	351
	macular hole surgery. Retina. 2017;37(2):283-290. doi:10.1097/IAE.000000000001124	352
16.	Sebag J. Vitreous in Health and Disease. Springer Science+Business Media; 2014. doi:10.1007/978-1-4939-1086-1_10	353
17.	Schachat, Wilkinson, Charles P., Hinton, David R., Sadda, SriniVas R., Wiedemann, Peter AP. Ryan's Retina. 6th ed. Elsevier;	354
	2018. https://www.clinicalkey.com.au/dura/browse/bookChapter/3-s2.0-C20141013440	355
18.	Aziz T, Fan H, Khan FU, Haroon M, Cheng L. Modified silicone oil types, mechanical properties and applications. Polym Bull.	356
	2019;76(4):2129-2145. doi:10.1007/s00289-018-2471-2	357
19.	Barca F, Caporossi T, Rizzo S. Silicone oil: Different physical proprieties and clinical applications. Biomed Res Int. 2014;2014.	358
	doi:10.1155/2014/502143	359

20. Knorr HL, Seltsam A, Holbach L, Naumann GO. [Intraocular silicone oil tamponade. A clinico-pathologic study of 36 enucleated eyes]. *Ophthalmologe*. 1996;93(2):130-138. http://www.ncbi.nlm.nih.gov/pubmed/8652977 361

- Biswas J, Verma A, Davda MD, Ahuja S, Pushparaj V. Intraocular tissue migration of silicone oil after silicone oil tamponade: 362 A histopathological study of enucleated silicone oil-filled eyes. *Indian J Ophthalmol.* 2008;56(5):425-428. doi:10.4103/0301- 363 4738.42425 364
- Wickham L, Asaria RH, Alexander R, Luthert P, Charteris DG. Immunopathology of intraocular silicone oil: Enucleated eyes. 365 Br J Ophthalmol. 2007;91(2):253-257. doi:10.1136/bjo.2006.103564
   366
- Papp A, Kiss EB, Tímár Ö, et al. Long-term exposure of the rabbit eye to silicone oil causes optic nerve atrophy. *Brain Res* 367 *Bull*. 2007;74(1-3):130-133. doi:10.1016/j.brainresbull.2007.06.002 368
- Lee YH, Lee JE, Shin Y II, Lee KM, Jo YJ, Kim JY. Longitudinal changes in retinal nerve fiber layer thickness after vitrectomy
  for rhegmatogenous retinal detachment. *Investig Ophthalmol Vis Sci.* 2012;53(9):5471-5474. doi:10.1167/iovs.12-9782
  370
- Ichsan AM, Tajuddin AS, Muhiddin HS, Budu, Umar BT, Waspodo N. Visual acuity and contrast sensitivity outcomes based on photoreceptor layer after retinal reattachment surgery. *Edorium J Ophthalmol*. 2019;3(2):1-8. doi:10.5348/100002o02ai2019oa 372
- Soheilian M, Mazareei M, Mohammadpour M, Rahmani B. Comparison of silicon oil removal with various viscosities after 373 complex retinal detachment surgery. *BMC Ophthalmol.* 2006;6:1-6. doi:10.1186/1471-2415-6-21 374
- Kartasasmita A, Kusdiono W, Virgana R, Boesorie S. Emulsification Analysis of 1000 cs and 5000 cs Silicone Oil after 375
  Rhegmatogenous Retinal Detachment Vitrectomy Surgery. Open J Ophthalmol. 2017;07(04):231-239. 376
  doi:10.4236/ojoph.2017.74031
- Scott IU, Flynn HW, Murray TG, Smiddy WE, Davis JL, Feuer WJ. Outcomes of complex retinal detachment repair using 1000- vs 5000-centistoke silicone oil. *Arch Ophthalmol.* 2005;123(4):473-478. doi:10.1001/archopht.123.4.473
   379
- Bolukbasi S. The Effect of Silicone Oil Endotamponade on Subfoveal Choroidal Thickness After Pars Plana Vitrectomy for
  Rhegmatogenous Retinal Detachment. *Beyoglu Eye J.* 2019;4(2):97-101. doi:10.14744/bej.2019.25338
  381
- 30. Nassar GA, Youssef MM, Hassan LM, Makled HS. Retinal Sensitivity before and after Silicone Oil Removal Using
  382 Microperimetry. J Ophthalmol. 2019;2019. doi:10.1155/2019/2723491
  383
- Abu Al-Naga ABFAA-N, Khalil HF, Mostafa MM, Gomaa BIK. Macular Microstructure Assessment by Optical Coherence 384 Tomography and Fundus Fluorescein Angiography before and after Silicone Oil Removal. *Egypt J Hosp Med*. 2019;75(6):3083-385 3092. doi:10.21608/ejhm.2019.34242
- Brănişteanu DC, Moraru A, Bîlha A. Anatomical results and complications after silicone oil removal. *Rom J Ophthalmol.* 387 2017;61(4):261-266. doi:10.22336/rjo.2017.47
  388
- 33. Saleh OA, Fleissig E, Barr CC. Outcomes After the Use of Silicone Oil in Complex Retinal Detachment Repair. J Vitreoretin 389 Dis. 2020;4(2):96-102. doi:10.1177/2474126419896658 390
- Issa R, Xia T, Zarbin MA, Bhagat N. Silicone oil removal: post-operative complications. *Eye*. 2020;34(3):537-543.
  doi:10.1038/s41433-019-0551-7
  392
- Jawad M, Khan B, Shah MA, Qayum I, Aftab M. Changes Of Intraocular Pressure In Vitrectomised Eyes After Removal Of Silicone Oil. J Ayub Med Coll Abbottabad. 2016;28(2):327-330.
   394
- Wolf S, Schön V, Meier P, Wiedemann P. Silicone oil-RMN3 mixture ('heavy silicone oil') as internal tamponade for 395 complicated retinal detachment. *Retina*. 2003;23(3):335-342. doi:10.1097/00006982-200306000-00008
  396
- 37. Er D, Öner H, Kaya M, Dönmez O. Evaluation of the effects of silicone oil on the macula with optical coherence tomography 397 with retinal detachment. Turkish Ophthalmol. 2021;51(4):218-224. patients rhegmatogenous I 398 in doi:10.4274/tjo.galenos.2020.48376 399
- Faisal SM, Tahir MA, Achakzai NU, Abbasi S, Aziz-Ur-rehman. Effect of Silicon Oil Tamponade and Its Removal on Central
  Macular Thickness in Cases of Rhegmatogenous Retinal Detachment Using Swept Source OCT. *Pakistan J Ophthalmol.* 2022;38(4):234-238. doi:10.36351/pjo.v38i4.1437
- 39. Bae K, Lee SM, Kang SW, Kim ES, Yu SY, Kim KT. Atypical epiretinal tissue in full-thickness macular holes: Pathogenic and 403

	prognostic significance. Br J Ophthalmol. 2019;103(2):251-256. doi:10.1136/bjophthalmol-2017-311810	404
40.	Rabina G, Azem N, Barequet D, Barak A, Loewenstein A, Schwartz S. Silicone Oil Tamponade Effect on Macular Layer	405
	Thickness and Visual Acuity. Retina. 2020;40(5):998-1004. doi:10.1097/IAE.00000000002464	406
41.	Rabina G. FULL-THICKNESS MACULAR HOLE IN AGE-RELATED MACULAR DEGENERATION PATIENTS WITH	407
	TWO DISTINCT ENTITIES. J Retin Vitr Dis ?. 2021;41(10):2066-2072.	408
42.	Kheir WJ, Mehanna C-J, Koaik M, Bashshur Z. Macular Changes on Optical Coherence Tomography Before, During, and	409
	After Silicone Oil Tamponade for Macula-On Retinal Detachment: A Case Series. J Vitreoretin Dis. 2018;2(5):297-301.	410
	doi:10.1177/2474126418785538	411
43.	Caramoy A, Foerster J, Allakhiarova E, et al. Spectral-domain optical coherence tomography in subjects over 60 years of age,	412
	and its implications for designing clinical trials. Br J Ophthalmol. 2012;96(10):1325-1330. doi:10.1136/bjophthalmol-2012-301885	413
44.	Klettner A, Harms A, Waetzig V, Tode J, Purtskhvanidze K, Roider J. Emulsified silicone oil is taken up by and induces pro-	414
	inflammatory response in primary retinal microglia. Graefes Arch Clin Exp Ophthalmol. 2020;258(9):1965-1974.	415
	doi:10.1007/s00417-020-04763-z	416
45.	Takkar B, Azad R, Kamble N, Azad S. Retinal nerve fiber layer changes following primary retinal detachment repair with	417
	silicone oil tamponade and subsequent oil removal. J Ophthalmic Vis Res. 2018;13(2):124-129. doi:10.4103/jovr.jovr_134_16	418
46.	Mirza E. Evaluation of The Effect of Intraocular Silicone Oil on Retinal Nerve Fiber Layer Thickness in Patients Treated with	419
	Pars Plana Vitrectomy and Endolaser for Rhegmatogenous Retinal Detachment. Retin Vitr. 2018;27(September):231-238.	420
47.	Raczyńska D, Mitrosz K, Raczyńska K, Glasner L. The Influence of Silicone Oil on the Ganglion Cell Complex After Pars	421
	Plana Vitrectomy for Rhegmatogenous Retinal Detachment. Curr Pharm Des. 2018;24(29):3476-3493.	422
	doi:10.2174/1381612824666180813115438	423
48.	Morescalchi F, Costagliola C, Duse S, et al. Heavy silicone oil and intraocular inflammation. Biomed Res Int. 2014;2014.	424
	doi:10.1155/2014/574825	425
49.	Pichi F, Hay S, Abboud EB. Inner retinal toxicity due to silicone oil: a case series and review of the literature. Int Ophthalmol.	426
	2020;40(9):2413-2422. doi:10.1007/s10792-020-01418-0	427
50.	Doslak MJ. A Theoretical study of the effect of silicone oil on the electroretinogram. Investig Ophthalmol Vis Sci.	428
	1988;29(12):1881-1884.	429
51.	Christou EE, Zafeiropoulos P, Bagli E, Katsanos A, Asproudis I, Stefaniotou M. Electroretinogram changes before and after	430
	silicone oil removal in eyes with macula-off rhegmatogenous retinal detachment. 2022;3(December):119-127.	431
		432 433

# **FIGURES**

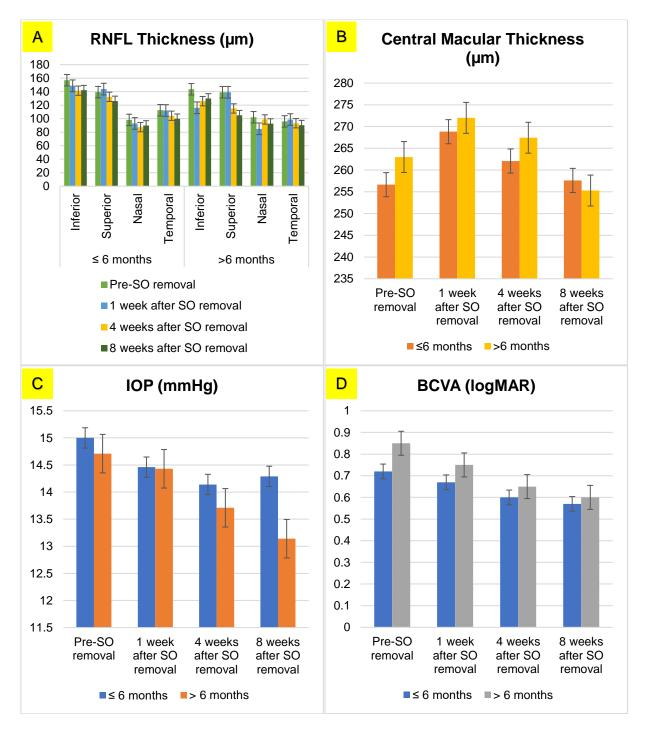

Figure 1. Average value of (A) RNFL thickness, (B) CMT, (C) IOP, and (D) BCVA based on duration of use SO on measurement time of pre and post silicone oil removal in rhegmatogenous retinal detachment patients.

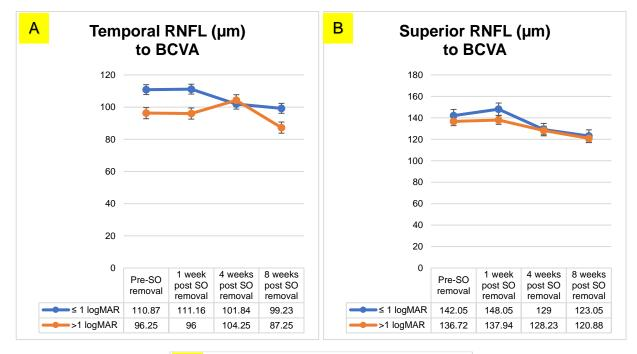

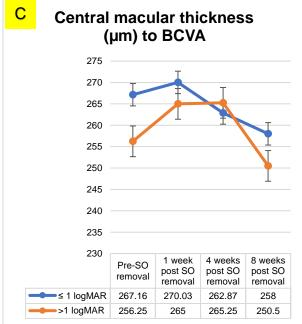

**Figure 2**. (A)Temporal RNFL thickness, (B) Superior RNFL thickness and (C) Central Macular thickness to BCVA in rhegmatogenous retinal detachment patients pre- and post-SO removal.

# **COVER LETTER**

Date: 09th February 2023

To The Editor, Vision

I am enclosing herewith of revised manuscript entitled:

## RETINAL NERVE FIBER LAYER CHANGES AFTER INTRAOCULAR SILICONE OIL TAMPONADE IN RHEGMATOGENOUS RETINAL DETACHMENT

We are looking for possible evaluation and publication in VISION. The aim of this paper is to assess retinal nerve fibre layer thickness changes in rhegmatogenous retinal detachment (RRD) patients using silicone oil (SO) tamponade and subsequent evacuation.

Submitted manuscript is a research letter.

The corresponding author of this manuscript is **Andi Muhammad Ichsan** (am\_ichsan@med.unhas.ac.id) and contribution of the authors as mentioned below:

Fitri Annur Chikmah<sup>1,2</sup>, Andi Muhammad Ichsan<sup>1,2,3\*</sup>, Itzar Chaidir Islam<sup>1</sup>, Joko Hendarto<sup>2,4</sup>, Habibah Setyawati Muhiddin<sup>1,2,3</sup>, Budu<sup>1,2,3</sup>

Authors affiliation:

<sup>1</sup>Ophthalmology Department, Faculty of Medicine, Hasanuddin University, Makassar, Indonesia <sup>2</sup>Hasanuddin University Hospital, Makassar, Indonesia <sup>3</sup>JEC Orbita, Makassar, Indonesia

<sup>4</sup>Public Health Medicine Department, Faculty of Medicine, Hasanuddin University, Makassar, Indonesia

With the submission of this manuscript, I would like to undertake that:

- 1. All authors of this paper have directly participated in the planning, execution, or analysis of this study;
- 2. All authors of this paper have read and approved the final version submitted;
- 3. The contents of this manuscript have not been copyrighted or published previously;
- 4. The contents of this manuscript are not now under consideration for publication elsewhere;
- 5. The contents of this manuscript will not be copyrighted, submitted, or published elsewhere, while acceptance by the Journal is under consideration;
- 6. There are no directly related manuscripts or abstracts, published or unpublished, by any authors of this paper;
- 7. My Institute's Department of Ophthalmology, Hasanuddin University, Makassar, Indonesia representative is fully aware of this submission.

Best regards,

Andi Muhammad Ichsan JI.Perintis Kemerdekaan Km.10, Makassar Tel.: +6281342280880, Postal code: 90245

## **REVIEWER 3**

1. Authors presented an interesting analysis of INTRA-OCULAR SILICONE OIL TAMPONADE treatment. However, I feel figures are not clearly presented.

## Response:

We have already added some explanations about the figures and tables in our manuscript (manuscript line 152-169).

2. Average values should be presented with standard deviation bars on figure 1.

### Response:

Based on your suggestion, we have already added the standard deviation bars on all figures (manuscript line 152-169).

3. The groups in the table 2 (x vs y) are not clear, please present groups in more comprehensible way.

## **Response:**

We have already removed the "X vs Y" statement from table 2. Basically, the meaning of x and y previously was to explain the comparison between each groups (Group 1: Pre-SO removal; Group 2: 1 week post SO removal; Group 3: 4 weeks post SO removal; Group 4: 8 weeks post SO removal). It shown in manuscript line 155-164.

# **REVIEWER 2**

It would be useful to supplement the discussion with electrophysiological findings (ERG) after SO application  $\rightarrow$  Invest Ophthalmol Vis Sci. 1988 Dec;29(12):1881-4.

## Response:

Thank you for your kind suggestion and information, we agree to your suggestion that ERG examination after silicone oil removal is may increase the value of this study, but unfortunately, we did not perform the ERG examination due to the lack of equipment facility in our hospital. So, we added the ERG information in our discussion section (manuscript line 288-294).

## **REVIEWER 1**

Comments on the article: Changes in the retinal nerve fiber layer after intraocular tamponade with silicone oil in rhegmatogenous retinal detachment.

 The work analyzes preoperative ocular variables and after silicone oil removal; in addition to measuring intraocular pressure, best corrected visual acuity, macular thickness, and nerve fiber layer thickness; The clinical characteristics of rhegmatogenous retinal detachments should be included for analysis, such as their location, extension, macular involvement, anteroposterior diameter of the eye, and mechanism of production of the detachment, since these factors could modify the outcome of the variables studied.

## **Response:**

Thank you for your kind suggestion, our study did not measure the clinical characteristic of the RRD as mention above, because some of the characteristics already became our exclusion criteria. We realized that BCVA outcome is closely related to status of macula. Unfortunately, this study did not measure the relation between macular status on the baseline (pre-op) with the visual outcome. The purpose of our study is just to assess RNFL thickness changes in rhegmatogenous retinal detachment patients using SO tamponade and subsequent its removal, so we excluded any unrelated conditions that may cause bias for the measurement of RNFL thickness such as that have macular off or any kind of involvement of macula, traumatic history, etc (manuscript line 98-101 and 108-116).

2. What was the medical criteria to indicate the removal of intraocular silicone oil? **Response:** 

The criteria for oil removal in our study were:

- 1. Complete retinal attachment
- 2. Any signs of silicone oil emulsification

These statements are already written in our main manuscript line 117-120.

3. What clinical characteristics did the patients treated with silicone for more than 6 months have? **Response:** 

Decision for silicone oil removal based on the reattachment status of the retina. Most of patients were removed SO less than 6 months, but some of patients have prolong SO removal due to covid-19 lockdown regulation.