

	Dipicu oleh*: Serbuk sari tanaman, debu rumah, debu rambut / epitel binatang (anjing, kucing)	2 1	
4.	Merasa memiliki alergi	2	
5.	Tes alergi sebelumnya positif	2	
6.	Pernah didiagnosis alergi sebelumnya	1	
7.	Riwayat alergi pada keluarga	2	
Total skor			

*Dibagi menurut analisis faktor : 1.Setidaknya 1 gejala, 2.Setidaknya 1 triger

Total skor dalam kuesioner SFAR ini dalam rentang 0–16.

Pasien rinitis alergi ditegakkan jika skor ≥ 7

Pasien non-rinitis alergi dengan skor < 7

DAFTAR PUSTAKA

- Abe Yasuhiko, Sasaki Yu, Yaoita Takao. 2017. Diagnosis and treatment of eosinophilic esophagitis in clinical practice. Clin J Gastroenterol. <https://doi.org/10.1007/s12328-017-0725-4>
- Arif Mansyur. 2015. Penuntun Praktikum Hematologi.Fakultas Kedokteran Universitas Hasanuddin, Makassar. (2015); 3-6
- Amir Mari, Emmanoulla Tsoukali, Afif Yacob. 2018. Eosinophilic Esophagitis in Adults: A Concise Overview of an Evolving Disease. Korean J Farm Med. <https://doi.org/10.4082/kjfm.18.0162>
- Anis K, Chadnani A, Ahmed U, Shaukat F. 2019. Retrospective Analysis of Eosinophilic Esophagitis in Patients with Refractory Gastroesophageal Reflux Disease. Gastroenterology / Hepatology, Pakistan Kidney and Liver Institute, Lahore, PAK. <https://doi.10.7759/cureus.5252>
- Bell A, Harmening DM, Hughes VC. 2009. Morphology of Human Blood and Marrow Cells. In: Clinical Hematology and

Fundamentals of Hemostasis. Vol. 5. Philadelphia: F. A. Davis Company: 5, 20-1

Borgstein J. 2012. Foreign bodies. In: The basic Ear Nose Throat. Saunders Elsevier; Philadelphia; pg 91-98

Bahgat M et al. 2015. Eosinophilic oesofagitis. In : A systematic review for otolaryngologists. *J Laryngol Otol.* 2015;129(12):1156–66

Chen Xia, Wang Fei. 2018. Refractory Gastroesophageal Reflux Disease (GERD) Symptoms. Medical Center for Digestive Diseases, The Second Affiliated Hospital of Nanjing Medical University, Nanjing, China.

<http://dx.doi.org/10.5772/intechopen.80792>

Claudia Cristina, Humberto Setsuo Kishi, Ana Luiza Silva-Werneck, Joaquim Prado Pinto de Moraes-Filho. 2011. Eosinophilic esofagitis in patients with typical gastroesophageal reflux disease symptoms refractory to proton pump inhibitor. Brazil. CLINICS 2011;66(4):557-56. <http://doi.10.1590/S1807-59322011000400006>

Compean Garcia D, Gonzalez Alberto J, Garcia Marufo Antonio Cesar, et.al. 2010. Prevalence of Eosinophilic Esophagitis in Patients with Refractory Gastroesophageal reflux Symptom: a

Prospective Study. Italian. Elsevier 2010;204-208.

<https://doi.10.1016/j.dld.2010.08.002>

Floch Martin H. 2010. Eosinophilic Esophagitis.In : Netter's Gastroenterology. 2nd ed. Saunders Elsevier 2010;64-65

Fock KM, Talley NJ, Fass R, et al. 2008. Asia-Pacific consensus on the management of gastroesophageal reflux disease: update. J Gastroenterol Hepatol 2008;23:8-22.

Foroutan Mojgan, Morouzi Alireza, Molaei Mahza et. al. 2008. Eosinofilik Esogagit in Patients with Refractory Gastroesophageal Reflux Disease. Department of Gastroenterology, Tehran University of Medical Sciences, Tehran, Iran. <https://doi.10.1007/s10620-008-0706-z>

Fujiwara Yasuhiro, Sugawa Takashi, Tanaka Fumio et.al. 2012. A Multicenter Study on the Prevalence of Eosinophilic Esophagitis and PPI-Responsive Esophageal Eosinophilic Infiltration. 1 Department of Gastroenterology, Osaka City University Graduate School of Medicine, Japan.

<https://10.2169/internalmedicine.51.8670>

- Furuta GT, Katzka D. 2015. Eosinophilic Esophagitis. *N Engl J Med.* 2015 October 22; 373(17): 1640–1648.
<https://doi:10.1056/NEJMra1502863>
- Gde Waisampayana Putra AA, I Dewa Nyoman Wibawa. 2020. Gambaran hasil pemeriksaan endoskopi pada pasien dispepsia di Rumah Sakit Umum Pusat (RSUP) Sanglah tahun 2015. Dalam: Intisari Sains Medis 2020, Volume 11, Number 1: 35-40
- Gmeimer D, Von Rahden BHA, Meco C, Hutter J, Oberascher G. 2007. Flexible versus rigid endoscopy for treatment of foreign body impaction in the esophagus *Surg Endosc.*
- Gotlib J. 2012. World Health Organization-defined eosinophilic disorders: 2012 update on diagnosis, risk stratification, and management. *Am J Hematol;* 87(9): 903-14.
- Hapsar F, Syam AF, Makmun D. 2016. The Prevalence and Risk Factors of GERD among Indonesian Medical Doctors. *Makara J. Health Res.,* 2016, 20(2): 35-40.
- Hasosah MY, Sukkar GA, Alsahafi AF, Thabith AO, Fakieh ME, Al-Zahrani DM. 2011. Eosinophilic Esophagitis in Saudi Children: Symptomps, Histologys and Endoscopy. *Saudi J Gastroenterol* 2011;17:119-23

Herawati Sri Juniaty, Abla Ghanie, Puspa Zuleika. 2017. Esofagitis Eosinofilik. Dalam: Difficulty of Swallowing: Causes, Diagnosis and Treatment Update. 1st ed. UPT Universitas Sriwijaya: Palembang: 21-35

Iga Huerta F, Fernandes B, Troche Remez. 2016. Diagnosis and treatment of gastroesophageal refluxdisease: recommendations of the Asociación Mexicanade Gastroenterología.
<http://dx.doi.org/10.1016/j.rgmx.2016.04.003>

Kamath BM, Markowitz JE, Liacouras CA, 2006. Allergic Bowel Disease and Eosinofilik Gastroenteritis. In: Pediatric Gastrointestinal and Liver Disease, Patophysiology, Diagnose and Management, 3rd ed. Saunders Elsevier; Philadelphia; 534-8

Karamanolis P. Giorgious, Sifrim Daniel. 2013. Patients with refractory gastroesophageal reflux disease : diagnostic tools. Aretaieion Hospital, Athens Medical School, Athens, Greece; Queen Mary University of London, London, UK. *Annals of Gastroenterology* (2013) 26, 6-10

Kinoshita Y, Furuta K, Ishimaura N, Ishihara S. 2013. Clinical characteristics of Japanese patients with eosinophilic esophagitis and eosinophilic gastroenteritis. Department of Gastroenterology and Hepatology, Shimane University School of Medicine. J Gastroenterol (2013) 48:333–339. Japan; 333-39.

<https://DOI10.1007/s00535-012-0640-x>

Konikoff M, Blanchard C, Kirby C. 2006. Potential of Blood Eosinophils, Eosinophil-Derived Neurotoxin, and Eotaxin-3 as Biomarkers of Eosinophilic Esophagitis. Division of Allergy and Immunology, Department of Pediatrics, Ohio. CLINICAL GASTROENTEROLOGY AND HEPATOLOGY 2006;4:1328-36

Lacy P, Adamko DJ, Moqbel R. 2014. The Human Eosinofil. In: Wintrobe's Clinical Hematology. 13th ed. Philadelphia: Lippincott Williams & Wilkins: 160-80

L.O O, U.S E. The Challenges of Rigid Esophagoscopy in The Management of Esophageal Foreign Bodies in Port Harcourt. International Journal of Medicine and Medical Sciences. 2012;2(5):108-13.

Makmun D. Penyakit refluks gastroesofageal. 2009. Dalam: Buku Ajar Ilmu Penyakit Dalam. 5th Ed Jakarta: Pusat Penerbitan Departemen Ilmu Penyakit Dalam FKUI 2009. Pp 317-321.

Matthew Greenhawt, Seema S. Aceves, Jonathan Ms,Marc E. R. 2013. The Management of Eosinophytic Esophagitis. J Allergy Clin Immunol in Practice; 2013; Vol. 1: 332-40.

Mejia R, Nutman TB. 2012. Evaluation and differential diagnosis of marked, persistent eosinophilia. Semin Hematol. Philadelphia; 49(2):149-59.

Modlin IM, Hunt RH, Malfertheiner, Quigley EM, Tytgat GNJ, Tack J. 2009. Diagnosis and management of nonerosive reflux disease- the Vevey NERD consensus group (2009); 80:74-88.

Nabi Zaheer, Karyampudi Arun, Reddy Nageswar. 2019. Refractory Gastroesophageal Reflux Disease: Pathophysiology, Diagnosis, and Management. Department of Medical Gastroenterology, Asian Institute of Gastroenterology, India. EMJ Gastroenterol. 2019; 8(1):62-71

Naik Rishi D, Meyers Matthew, Vaezi D. Michael. 2020. Treatment of Refractory Gastroesophageal Reflux Disease. Gastroenterology & Hepatology Vol.16. 2020; p.196-205

Netter Frank H. 2014. Topography and Constriction of Esophagus.In :
Atlas of Human Anatomy. 6th ed. Saunders Elsevier 2014;228-
30

Nguyen H, Gotlib J. Eosinophilic Neoplasms and Hypereosinophilic
Syndrome. In: Wintrobe's Clinical Hematology. 13th ed.
Philadelphia: Lippincott Williams & Wilkins; 17:46-56

Patrick Lyn ND.2011. Gastroesophageal Reflux Disease (GERD) : A
Review of Conventional and Alternative Treatments. Altern Med
Rev 2011;16(2):116-133

Plaz Jose F, Natale RG, Salazar Gonzalves G. 2014. Dysphagia and
Eosinophilic Infiltration of the Esophageal Muscular Layer: A
Case Report. J Med Cases. 2014;5(12):621-626

Rothenberg ME. 2009. Biology and Treatment of Eosinophilic Esophagitis.
In: Reviews in Basical and Clinical Gastroenterology. J Allergy
Clin Immunol; 2009; 137:1238-49.

Sandhu S. Dalbir, Fass Ronnie, 2018. Current Trends in the
Management of Gastroesophageal Reflux Disease. In: The
Esophageal and Swallowing Center, Division of
Gastroenterology and Hepatology, MetroHealth Medical Center,

Case Western Reserve University, Cleveland, OH, USA. Gut and Liver, Vol. 12, No. 1, January 2018, pp. 7-16

Santosh Kondekar, Pranav Pillai. 2018. Eosinophilia: An Ode to Lesser Known Facts. EC Paediatrics 7.11 (2018):1044-1051

Santos Marrcelli, Onofrio Fernanda, Oliveira Jeronimo. 2017. Pill Induced Esophagitis with mucosal Dissection: A case report. Journal of Gastroenterology research. J. gastroenterol Res (2017), 1(2): 74-76

Satta Paolo S, Oppia Francesco, Cabras Francesco. 2017. Overview of Patophysiological Feature of GERD. In: Minerva Gastroenterologica e Dietologica Vol.63. (2017):184-97. <https://doi.org/10.23736/S1121-421X.17.02390-X>

Spergel JM, 2007. Esophagitis Eosinophilic in adult and children : an evidence for food allergy components in many patients. Curr opin Allergy Immunology;7:274-8

SN Wickramasinghe WE. 2011. Normal blood cell. In : Porwit A, McCullough J, Erber WN, editor. Blood and Bone Marrow Pathology. Edisi ke-2. China: Elsevier; (2011):10-1.

Syam AF, Abdullah M, Rani AA. 2003. Prevalence of reflux esofagitis, Barret's esophagus and esophageal cancer in Indonesian people evaluation by endoscopy. *Canc Res Treat* 2003;5:83.

Syam AF, Chaidir Aulia, Kaka Renaldi, Marcellus Simadibrata et. al. 2014. Revisi Konsensus Nasional Penatalaksanaan Penyakit Refluks Gastroesophageal di Indonesia. Jakarta: PGI; hal 2-20

Takubo K. 2012. Pathology of the esophagus. 2nd edition. Hong Kong: Springer, 2007 : 8-10.

Tarigan CR, Pratomo Bogi. 2019. Analisis Faktor Resiko Gastroesophageal Refluks di RSUD Saiful Anwar Malang. Departemen Ilmu Penyakit Dalam Fakultas Kedokteran Universitas Brawijaya. Malang: Jurnal Penyakit Dalam Indonesia, 2019; 78-81.

Vakil N, van Zanten SV, Kahrilas P. 2006. The Montreal definition and classification of gastroesophageal reflux disease: a global evidence-based consensus. *Am J Gastroenterol* (2006); 101:1900-1920.

Valent P, Klion AD, Horny HP, Roufosse F, Gotlib J, Weller PF. 2012. Contemporary consensus proposal on criteria and classification

of eosinophilic disorders and related syndromes. J Allergy Clin Immunol; (2012); 130(3): 607-12.

Wibawa IDN, Purwadi Nyoman, Suryadarma IGA, 2018. Management of GERD : the Role of PPI. Denpasar Update in Gastroenterohepatologi (2018): 58-65.

Wu P, Xu SC, Chen Y, Zheng FF, Wang C, Hu P. 2008. Evaluation of symptoms and quality of life of non-erosive reflux disease patients. Chinese J of Dig (2008); 28:706-70.

Yasuhiko A, Sasaki Y, Yaoita T. 2017. Diagnosis and treatment of eosinophilic esophagitis in clinical practice. Clin J Gastroenterol (2017) 10:87–102

Young A, Kumar MA, Thota PN. 2020. GERD : A Practical Approach. CLEVELAND CLINIC JOURNAL OF MEDICINE. VOL 87 No.4; (2020);223-30.

Zini G. 2012. Abnormalities in leukocyte morphology and number. In : Porwit A, McCullough J, Erber WN, ed. Blood and Bone Marrow Pathology. 2nd Ed. China: Elsevier; (2012); 256-7.

DOKUMENTASI PENELITIAN



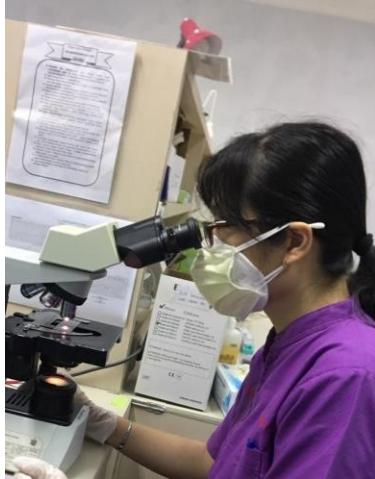

HASIL PEMERIKSAAN PATOLOGI ANATOMI





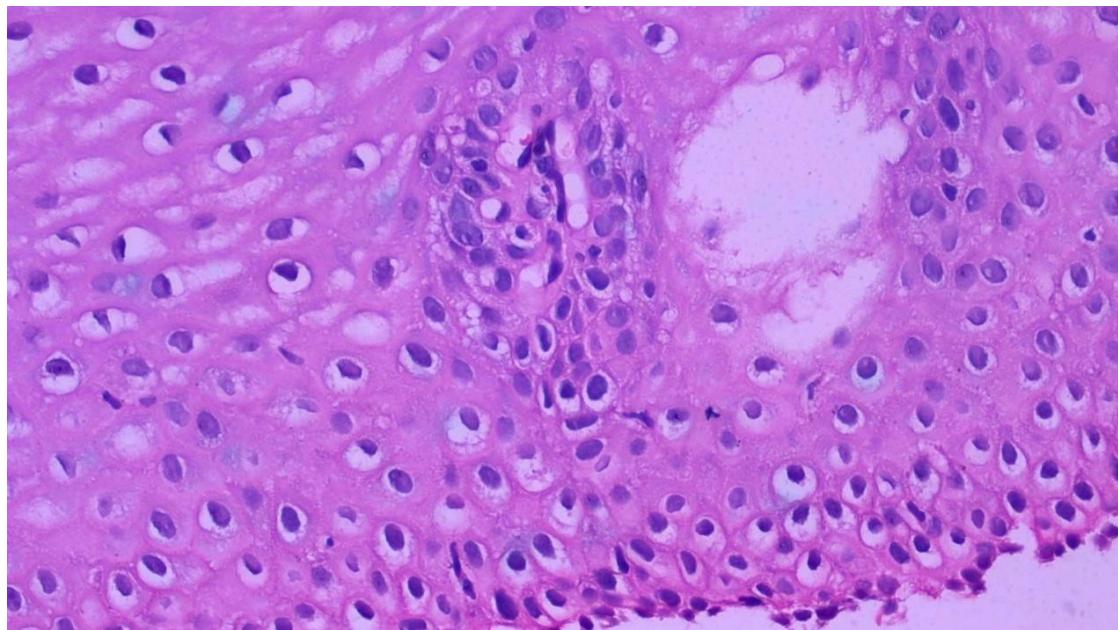

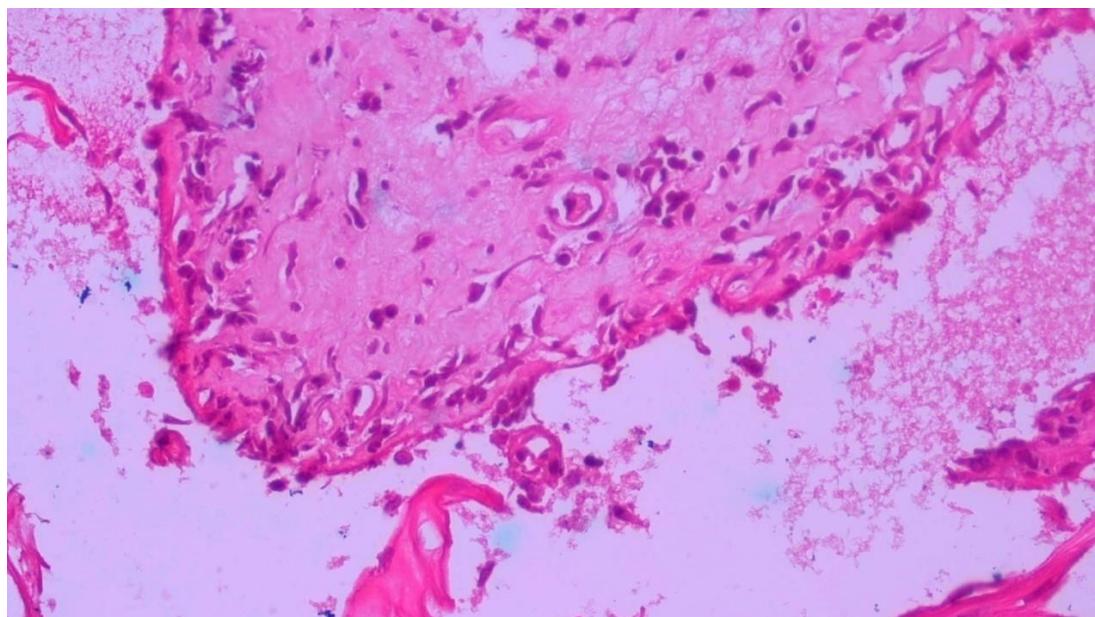

KEMENTERIAN PENDIDIKAN DAN KEBUDAYAAN
UNIVERSITAS HASANUDDIN FAKULTAS KEDOKTERAN
KOMITE ETIK PENELITIAN KESEHATAN
RSPTN UNIVERSITAS HASANUDDIN
RSUP Dr. WAHIDIN SUDIROHUSODO MAKASSAR
Sekretariat : Lantai 2 Gedung Laboratorium Terpadu



JL.PERINTIS KEMERDEKAAN KAMPUS TAMALANREA KM.10 MAKASSAR 90245.

Contact Person: dr. Agussalim Bukhari.,MMed,PhD, Sp.GK. TELP. 081241850858, 0411 5780103, Fax : 0411-581431

REKOMENDASI PERSETUJUAN ETIK

Nomor : 112/UN4.6.4.5.31/ PP36/ 2021

Tanggal: 23 Februari 2021

Dengan ini Menyatakan bahwa Protokol dan Dokumen yang Berhubungan Dengan Protokol berikut ini telah mendapatkan Persetujuan Etik :

No Protokol	UH20100567	No Sponsor Protokol	
Peneliti Utama	dr. Mariska Regina Kaurray	Sponsor	
Judul Peneliti	Perbandingan Kadar Eosinofil dalam Darah Perifer dan Jaringan Esofagus pada Pasien GERD Refrakter di Makassar		
No Versi Protokol	2	Tanggal Versi	19 Februari 2021
No Versi PSP	2	Tanggal Versi	19 Februari 2021
Tempat Penelitian	RS Universitas Hasanuddin dan RS Dr. Wahidin Sudirohusodo Makassar		
Jenis Review	<input type="checkbox"/> Exempted <input type="checkbox"/> Expedited <input checked="" type="checkbox"/> Fullboard Tanggal 18 November 2020	Masa Berlaku 22 Februari 2021 sampai 22 Februari 2022	Frekuensi review lanjutan
Ketua Komisi Etik Penelitian Kesehatan FKUH	Nama Prof.Dr.dr. Suryani As'ad, M.Sc.,Sp.GK (K)	Tanda tangan 	
Sekretaris Komisi Etik Penelitian Kesehatan FKUH	Nama dr. Agussalim Bukhari, M.Med.,Ph.D.,Sp.GK (K)	Tanda tangan 	

Kewajiban Peneliti Utama:

- Menyerahkan Amandemen Protokol untuk persetujuan sebelum di implementasikan
- Menyerahkan Laporan SAE ke Komisi Etik dalam 24 Jam dan dilengkapi dalam 7 hari dan Lapor SUSAR dalam 72 Jam setelah Peneliti Utama menerima laporan
- Menyerahkan Laporan Kemajuan (progress report) setiap 6 bulan untuk penelitian resiko tinggi dan setiap setahun untuk penelitian resiko rendah
- Menyerahkan laporan akhir setelah Penelitian berakhir
- Melaporkan penyimpangan dari protokol yang disetujui (protocol deviation / violation)
- Mematuhi semua peraturan yang ditentukan